Royal College of
Obstetricians &
Gynaecologists

The Management of Ovarian Cysts in Postmenopausal Women

Green-top Guideline No. 34

July 2016

The Management of Ovarian Cysts in Postmenopausal Women

This is the second edition of this guideline, which was previously published in 2003, and reviewed in 2010, under the title 'Ovarian Cysts in Postmenopausal Women'.

Executive summary of recommendations

Diagnosis and significance of ovarian cysts in postmenopausal women

How are ovarian cysts diagnosed in postmenopausal women and what initial investigations should be performed?

Clinicians should be aware of the different presentations and significance of ovarian cysts in postmenopausal women. [*New 2016*] ✓

In postmenopausal women presenting with acute abdominal pain, the diagnosis of an ovarian cyst accident should be considered (e.g. torsion, rupture, haemorrhage). [*New 2016*] ✓

It is recommended that ovarian cysts in postmenopausal women should be initially assessed by measuring serum cancer antigen 125 (CA125) level and transvaginal ultrasound scan (see sections 4.3.1 and 4.4.1). **A**

What is the role of history and clinical examination in postmenopausal women with ovarian cysts?

A thorough medical history should be taken from the woman, with specific attention to risk factors and symptoms suggestive of ovarian malignancy, and a family history of ovarian, bowel or breast cancer. [*New 2016*] **D**

Where family history is significant, referral to the Regional Cancer Genetics service should be considered. [*New 2016*] ✓

Appropriate tests should be carried out in any postmenopausal woman who has developed symptoms within the last 12 months that suggest irritable bowel syndrome, particularly in women over 50 years of age or those with a significant family history of ovarian, bowel or breast cancer. [*New 2016*] **C**

A full physical examination of the woman is essential and should include body mass index, abdominal examination to detect ascites and characterise any palpable mass, and vaginal examination. [*New 2016*] **C**

What blood tests should be performed in postmenopausal women with ovarian cysts?

CA125

CA125 should be the only serum tumour marker used for primary evaluation as it allows the Risk of Malignancy Index (RMI) of ovarian cysts in postmenopausal women to be calculated. [*New 2016*] **B**

CA125 levels should not be used in isolation to determine if a cyst is malignant. While a very high value may assist in reaching the diagnosis, a normal value does not exclude ovarian cancer due to the nonspecific nature of the test. [*New 2016*] **B**

Other tumour markers

There is currently not enough evidence to support the routine clinical use of other tumour markers, such as human epididymis protein 4 (HE4), carcinoembryonic antigen (CEA), CDX2, cancer antigen 72-4 (CA72-4), cancer antigen 19-9 (CA19-9), alphafetoprotein (α-FP), lactate dehydrogenase (LDH) or beta-human chorionic gonadotrophin (β-hCG), to assess the risk of malignancy in postmenopausal ovarian cysts. [*New 2016*] **B**

What imaging should be employed in the assessment of ovarian cysts in postmenopausal women?

What is the role of ultrasound scanning in categorising cysts?

A transvaginal pelvic ultrasound is the single most effective way of evaluating ovarian cysts in postmenopausal women. [*New 2016*] **A**

Transabdominal ultrasound should not be used in isolation. It should be used to provide supplementary information to transvaginal ultrasound particularly when an ovarian cyst is large or beyond the field of view of transvaginal ultrasound. [*New 2016*] **A**

On transvaginal scanning, the morphological description and subjective assessment of the ultrasound features should be clearly documented to allow calculation of the risk of malignancy. [*New 2016*] **C**

Transvaginal ultrasound scans should be performed using multifrequency probes by trained clinicians with expertise in gynaecological imaging. [*New 2016*] **C**

What is the role of Doppler and three-dimensional ultrasound studies?

Colour flow Doppler studies are not essential for the routine initial assessment of ovarian cysts in postmenopausal women. **C**

Spectral and pulse Doppler indices should not be used routinely (resistive index, pulsatility index, peak systolic velocity, time-averaged maximum velocity) to differentiate benign from malignant ovarian cysts, as their use has not been associated with significant improvement in diagnostic accuracy over morphologic assessment by ultrasound scan. **B**

Three-dimensional ultrasound morphologic assessment does not appear to improve the diagnosis of complex ovarian cysts and its routine use is not recommended in the assessment of postmenopausal ovarian cysts. [*New 2016*] **B**

What is the role of computed tomography (CT) scan, magnetic resonance imaging (MRI) and other cross-sectional imaging?

CT, MRI and positron emission tomography (PET)-CT scans are not recommended for the initial evaluation of ovarian cysts in postmenopausal women. **B**

CT scan

CT should not be used routinely as the primary imaging tool for the initial assessment of ovarian cysts in postmenopausal women because of its low specificity, its limited assessment of ovarian internal morphology and its use of ionising radiation. [*New 2016*] **B**

If, from the clinical picture, ultrasonographic findings and tumour markers, malignant disease is suspected, a CT scan of the abdomen and pelvis should be arranged, with onward referral to a gynaecological oncology multidisciplinary team. [*New 2016*]

B

MRI

MRI should not be used routinely as the primary imaging tool for the initial assessment of ovarian cysts in postmenopausal women.

B

MRI should be used as the second-line imaging modality for the characterisation of indeterminate ovarian cysts when ultrasound is inconclusive. [*New 2016*]

B

PET-CT scan

Current data do not support the routine use of PET-CT scanning in the initial assessment of postmenopausal ovarian cysts. Data suggest there is no clear advantage over transvaginal ultrasonography.

C

Initial assessment and estimation of the risk of malignancy

Which RMI should be used?

The 'RMI I' is the most utilised, widely available and validated effective triaging system for women with suspected ovarian cancer. [*New 2016*]

A

Although a RMI I score with a threshold of 200 (sensitivity 78%, specificity 87%) is recommended to predict the likelihood of ovarian cancer and to plan further management, some centres utilise an equally acceptable threshold of 250 with a lower sensitivity (70%) but higher specificity (90%). [*New 2016*]

A

CT of the abdomen and pelvis should be performed for all postmenopausal women with ovarian cysts who have a RMI I score greater than or equal to 200, with onward referral to a gynaecological oncology multidisciplinary team. [*New 2016*]

B

What other scoring systems are available and when should they be used?

Other scoring systems are described. OVA1® and Risk of Malignancy Algorithm require specific assays which may make routine use impractical. The International Ovarian Tumor Analysis (IOTA) classification, which is based on specific ultrasound expertise, has comparable sensitivity and specificity to RMI and forms an alternative for those experienced in this technique. [*New 2016*]

A

How do you manage ovarian cysts in postmenopausal women?

Do all postmenopausal women with ovarian cysts require surgical evaluation and is there a role for conservative management?

Asymptomatic, simple, unilateral, unilocular ovarian cysts, less than 5 cm in diameter, have a low risk of malignancy. In the presence of normal serum CA125 levels, these cysts can be managed conservatively, with a repeat evaluation in 4–6 months. It is reasonable to discharge these women from follow-up after 1 year if the cyst remains unchanged or reduces in size, with normal CA125, taking into consideration a woman's wishes and surgical fitness.

D

If a woman is symptomatic, further surgical evaluation is necessary (see section 6.1.2). [*New 2016*]

☑

A woman with a suspicious or persistent complex adnexal mass needs surgical evaluation (see section 6.1.2). [*New 2016*]

☑

What is the role of aspiration of ovarian cysts in postmenopausal women?

Aspiration is not recommended for the management of ovarian cysts in postmenopausal women except for the purposes of symptom control in women with advanced malignancy who are unfit to undergo surgery or further intervention.

B

Could postmenopausal ovarian cysts be managed by laparoscopy?

Women with a RMI I of less than 200 (i.e. at low risk of malignancy) are suitable for laparoscopic management. [*New 2016*]

B

Laparoscopic management of ovarian cysts in postmenopausal women should be undertaken by a surgeon with suitable experience.

☑

Laparoscopic management of ovarian cysts in postmenopausal women should comprise bilateral salpingo-oophorectomy rather than cystectomy.

C

Women undergoing laparoscopic salpingo-oophorectomy should be counselled preoperatively that a full staging laparotomy will be required if evidence of malignancy is revealed. [*New 2016*]

☑

Where possible, the surgical specimen should be removed without intraperitoneal spillage in a laparoscopic retrieval bag via the umbilical port. This results in less postoperative pain and a quicker retrieval time than when using lateral ports of the same size. Transvaginal extraction of the specimen is also acceptable, if the surgeon has the available expertise. [*New 2016*]

B

When should laparotomy be undertaken?

All ovarian cysts that are suspicious of malignancy in a postmenopausal woman, as indicated by a RMI I greater than or equal to 200, CT findings, clinical assessment or findings at laparoscopy, require a full laparotomy and staging procedure.

D

If a malignancy is revealed during laparoscopy or from subsequent histology, it is recommended that the woman be referred to a cancer centre for further management.

☑

Where should postmenopausal women with ovarian cysts be managed?

The appropriate location for the management should reflect the structure of cancer care in the UK. [*New 2016*]

D

Who should manage ovarian cysts in postmenopausal women?

While a general gynaecologist might manage women with a low risk of malignancy (RMI I less than 200) in a general gynaecology or cancer unit, women who are at higher risk should be managed in a cancer centre by a trained gynaecological oncologist, unless the multidisciplinary team review is not supportive of a high probability of ovarian malignancy. [*New 2016*]

D

Abbreviations

BSO bilateral salingo-oophorectomy
CT computed tomography
MDT multidisciplinary team
RMI risk of malignancy index
TAH total abdominal hysterectomy
TAS transabdominal scanning
TVS transvaginal scanning

Postmenopausal ovarian cyst
(cystic lesion 1 cm or more)

↓

Measure CA125
TVS ± TAS
Calculate RMI I

RMI I < 200
(low risk of malignancy)

RMI I ≥ 200
(increased risk of malignancy)

Cysts fulfilling **ALL** of the following criteria:

asymptomatic, simple cyst, < 5 cm, unilocular, unilateral

Cysts with **ANY** of the following features:

symptomatic, non-simple features, > 5 cm, multilocular, bilateral

CT scan (abdomen and pelvis)
Referral for gynaecological oncology MDT review

Consider **conservative** management

Consider surgery salpingo-oophorectomy (usually bilateral)

MDT review
High likelihood of ovarian malignancy

MDT review
Low likelihood of ovarian malignancy

Repeat assessment in 4–6 months
CA125, TVS ± TAS

Laparotomy
Full staging procedure by a trained gynaecological oncologist

Laparotomy
Pelvic clearance (TAH + BSO + omentectomy + peritoneal cytology) by a suitably trained gynaecologist

Resolve

Persistent unchanged

Change in features

Repeat assessment in another 4–6 months

Individualise treatment after discussion with woman

Discharge

Consider intervention

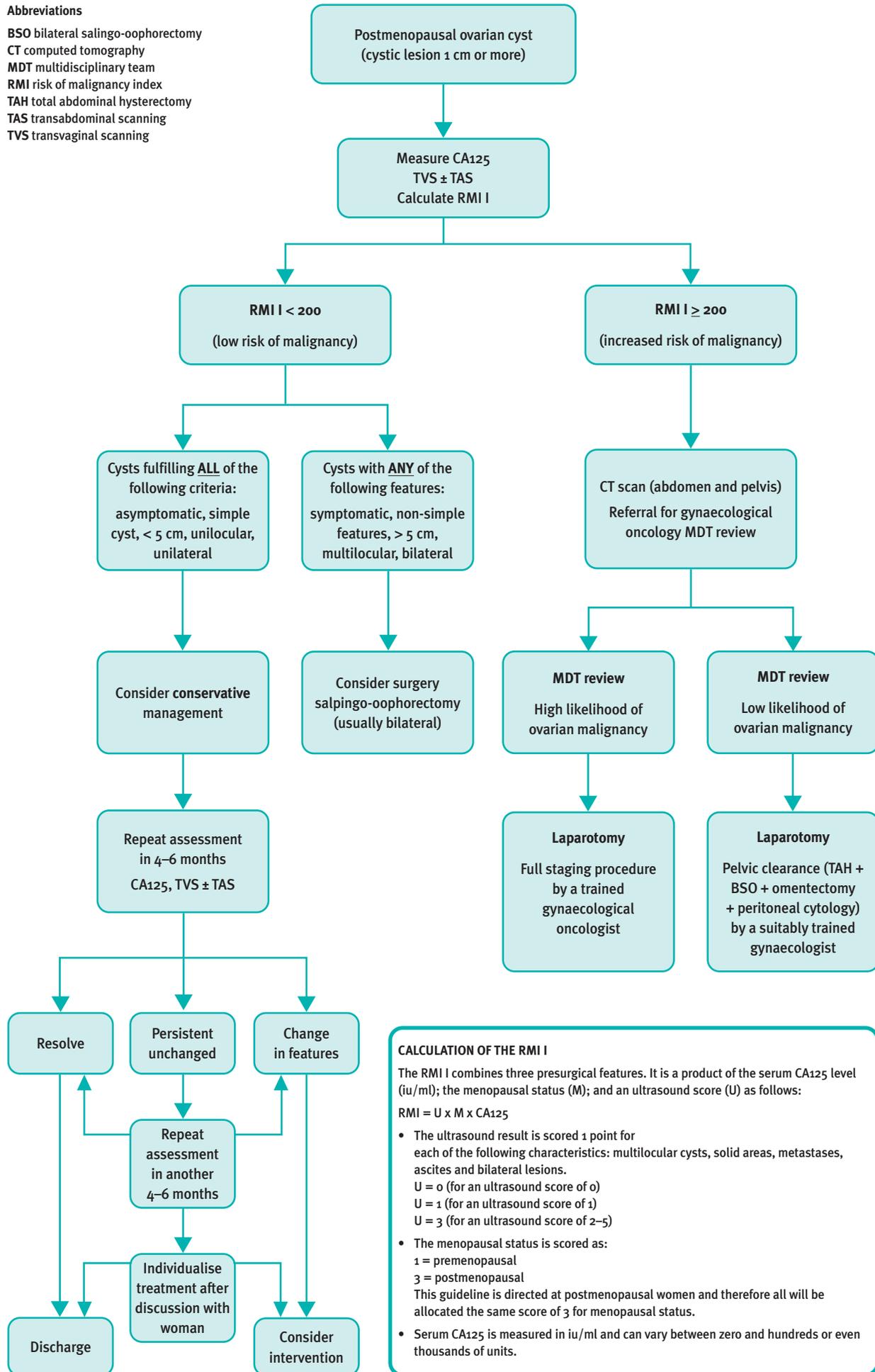

CALCULATION OF THE RMI I

The RMI I combines three presurgical features. It is a product of the serum CA125 level (iu/ml); the menopausal status (M); and an ultrasound score (U) as follows:

RMI = U x M x CA125

- The ultrasound result is scored 1 point for
  each of the following characteristics: multilocular cysts, solid areas, metastases, ascites and bilateral lesions.
  U = 0 (for an ultrasound score of 0)
  U = 1 (for an ultrasound score of 1)
  U = 3 (for an ultrasound score of 2–5)
- The menopausal status is scored as:
  1 = premenopausal
  3 = postmenopausal
  This guideline is directed at postmenopausal women and therefore all will be allocated the same score of 3 for menopausal status.
- Serum CA125 is measured in iu/ml and can vary between zero and hundreds or even thousands of units.

1. Purpose and scope

Ovarian cysts are diagnosed with increasing frequency in postmenopausal women as more patients are undergoing imaging in connection with medical care. An ovarian cyst inevitably raises the question of its relevance to the woman's symptoms and concerns for the possibility of ovarian cancer. The understandable fear of malignancy has driven many patients and their care providers to pursue further testing and surgical investigation.

The large numbers of ovarian cysts now being discovered by ultrasound and the low risk of malignancy of many of these cysts suggest that they need not all be managed surgically. The further investigation and management of these women has implications for morbidity, mortality, resource allocation and tertiary referral patterns.

This guideline aims to clarify when ovarian masses can be managed within a general gynaecological service or when referral to a specialist gynaecological oncology service is appropriate. This should help in determining whether surgical or expectant management is more appropriate. It should also help in avoiding unnecessary surgery or invasive or costly testing in the vast majority of patients in whom simple cysts are benign.

The management of confirmed ovarian malignancy is outside the remit of this guideline. Further information can be sought from the National Institute for Health and Care Excellence (NICE) clinical guideline 122[1] and the more recent Scottish Intercollegiate Guidelines Network (SIGN) guideline no. 135.[2]

2. Introduction and background epidemiology

Ovarian cysts are common in postmenopausal women. The exact prevalence is unknown given the limited amount of published data and the lack of established screening programmes for ovarian cancer.[3,4] However, studies[4-7] have estimated the incidence to be anywhere between 5% and 17%.

The greater use of ultrasound in gynaecological practice and the widespread generalised use of other imaging techniques such as computed tomography (CT) and magnetic resonance imaging (MRI) mean that an increasing proportion of these cysts will be found incidentally. However, cystic lesions in the postmenopausal ovary should only be reported as ovarian cysts, and considered significant, if they are 1 cm or more in size. Cystic lesions smaller than 1 cm are clinically inconsequential and it is at the discretion of the reporting clinician whether or not to describe them in the imaging report as they do not need follow-up.[8,9]

The vast majority of these identified cysts are benign. Therefore, the underlying management rationale is to distinguish between those cysts that are benign and those that are potentially malignant. The morbidity and outcomes can be improved by:[10-15]

- using conservative management where possible
- the use of laparoscopic techniques where appropriate, thus avoiding laparotomy where possible
- referral to a gynaecological oncologist when appropriate.

3. Identification and assessment of evidence

This guideline was developed in accordance with standard methodology for producing Royal College of Obstetricians and Gynaecologists (RCOG) Green-top Guidelines. MEDLINE, EMBASE and the Cochrane Library were searched. The search was restricted to articles published between 2001 and August 2015 in the English language. The databases were searched using all relevant Medical Subject Headings (MeSH) terms including all subheadings and this was combined with a keyword search. Search terms included 'ovarian cysts', 'pelvic mass', 'adnexal mass', 'ovarian mass', 'ovarian neoplasms' and 'postmenopause'. The

National Guideline Clearinghouse, NICE Evidence Search, Trip and Guidelines International Network were also searched for relevant guidelines.

Where possible, recommendations are based on available evidence. Areas lacking evidence are highlighted and annotated as 'good practice points'. Further information about the assessment of evidence and the grading of recommendations may be found in Appendix I.

4. Diagnosis and significance of ovarian cysts in postmenopausal women

4.1   How are ovarian cysts diagnosed in postmenopausal women and what initial investigations should be performed?

Clinicians should be aware of the different presentations and significance of ovarian cysts in postmenopausal women. ✓

In postmenopausal women presenting with acute abdominal pain, the diagnosis of an ovarian cyst accident should be considered (e.g. torsion, rupture, haemorrhage). ✓

It is recommended that ovarian cysts in postmenopausal women should be initially assessed by measuring serum cancer antigen 125 (CA125) level and transvaginal ultrasound scan (see sections 4.3.1 and 4.4.1). **A**

Ovarian cysts in postmenopausal women could present in one of three ways. Some women present with acute pain (e.g. torsion or rupture of a cyst) requiring immediate evaluation. Other women have their ovarian cysts identified during gynaecological investigations (e.g. for postmenopausal bleeding). Finally, some ovarian cysts are found incidentally in postmenopausal women undergoing investigations by other specialties for nongynaecological conditions (e.g. cross-sectional imaging for general surgical or medical indications).[16–18]

Evidence level 4

We did not identify any literature that would allow an estimate of the proportions of women with adnexal masses presenting by each route. The proportions are likely to vary by setting (primary or secondary health care), clinical referral patterns, patients' thresholds for seeking care, clinicians' thresholds for diagnostic tests, and many other factors.

In order to triage women and guide further management, an estimate needs to be made as to the risk that the ovarian cyst is malignant. At present, the recommended tests are serum CA125 measurement[19–22] *and* pelvic ultrasound[8,23–27] (see sections 4.3.1 and 4.4.1).[8,28–31] The anxiety and concerns for the possibility of ovarian cancer, and the women's understandable fear of malignancy should not be underestimated. The rationale behind and the limitations of any recommended test should be clearly and sensitively communicated to the woman, with an explanation of the results.[32–49]

Evidence level 1+

Where the initial imaging modality was a CT scan, unless this clearly indicated ovarian malignancy and widespread intra-abdominal disease, an ultrasound scan should be obtained in order to calculate the Risk of Malignancy Index (RMI).

4.2   What is the role of history and clinical examination in postmenopausal women with ovarian cysts?

A thorough medical history should be taken from the woman, with specific attention to risk factors and symptoms suggestive of ovarian malignancy, and a family history of ovarian, bowel or breast cancer.   **D**

Where family history is significant, referral to the Regional Cancer Genetics service should be considered.   **✓**

Appropriate tests should be carried out in any postmenopausal woman who has developed symptoms within the last 12 months that suggest irritable bowel syndrome, particularly in women over 50 years of age or those with a significant family history of ovarian, bowel or breast cancer.   **C**

A full physical examination of the woman is essential and should include body mass index (BMI), abdominal examination to detect ascites and characterise any palpable mass, and vaginal examination.   **C**

Family history can be used to define women who are at increased risk of ovarian cancer. A woman is defined as being at high risk of ovarian cancer if she has a first-degree relative (mother, father, sister, brother, daughter or son) affected by cancer within a family with:

- two or more individuals with ovarian cancer, who are first-degree relatives of each other
- one individual with ovarian cancer at any age and one with breast cancer diagnosed under age 50 years who are first-degree relatives of each other
- one relative with ovarian cancer at any age and two with breast cancer diagnosed under age 60 years who are connected by first-degree relationships
- three or more family members with colon cancer, or two with colon cancer and one with stomach, ovarian, endometrial, urinary tract or small bowel cancer in two generations. One of these cancers must be diagnosed under age 50 years and affected relatives should be first-degree relatives of each other
- one individual with both breast and ovarian cancer.

A woman is also considered at increased risk of ovarian cancer if she is a known carrier of relevant cancer gene mutations (e.g. *BRCA1*, *BRCA2*, mismatch repair genes), she is an untested first-degree relative of an individual with a relevant cancer gene mutation, or she is an untested second-degree relative, through an unaffected man, of an individual with a relevant cancer gene mutation.[2]   *Evidence level 2+*

Where family history is significant, referring the woman to the Regional Cancer Genetics service should be considered.

Ovarian cancer often presents with vague abdominal symptoms that are widely experienced among the general population (persistent abdominal distension, feeling full and/or loss of appetite, pelvic or abdominal pain, increased urinary urgency and/or frequency). Therefore, the challenge is to make the correct diagnosis as early as possible despite the nonspecific nature of symptoms and signs, and various indices have been developed to triage women for further investigations and correlate symptoms to the likelihood of ovarian cancer (e.g. Goff symptom index).[50,51] These indices are beyond the scope of this guideline. However, the symptoms described have greater significance in postmenopausal women, particularly over 50 years of age, if experienced persistently or on a frequent basis, or in those with a significant family history (two or more cases of ovarian or breast cancer diagnosed at an early age in first-degree relatives).[16–18,52]   *Evidence level 2+*

Although clinical examination has poor sensitivity in the detection of ovarian masses (15–51%),[53] its importance lies in the evaluation of any palpable mass for tenderness, mobility,

nodularity and ascites. Pelvic examinations, including a rectal exam, even under anaesthesia, have shown limited ability to identify an adnexal mass, especially with increasing patient BMI greater than 30. Nevertheless, features most consistently associated with an adnexal malignancy include a mass that is irregular, has a solid consistency, is fixed, nodular, or bilateral, or is associated with ascites. Postmenopausal women should be urgently referred to specialist services if physical examination identifies ascites and/or a pelvic or abdominal mass.[53-55]

Evidence level 2+

4.3 What blood tests should be performed in postmenopausal women with ovarian cysts?

4.3.1 CA125

CA125 should be the only serum tumour marker used for primary evaluation as it allows the RMI of ovarian cysts in postmenopausal women to be calculated.

B

CA125 levels should not be used in isolation to determine if a cyst is malignant. While a very high value may assist in reaching the diagnosis, a normal value does not exclude ovarian cancer due to the nonspecific nature of the test.

B

CA125 was first described by Bast in 1981.[19] CA125 is widely distributed in adult tissues. A routinely used cut-off value of 35 iu/ml is based upon the distribution of values in 99% of 888 healthy men and women.[20]

Evidence level 1+

The use of serum CA125 is well established, being raised in over 80% of epithelial ovarian cancer cases, but not in most primary mucinous ovarian cancers.[20,56-59] If a cut-off of 30 iu/ml is used, the test has a sensitivity of 81% and specificity of 75%.[28]

However, CA125 values can show wide variation, with lower levels (20 iu/ml) found in healthy postmenopausal women.[21,22,33,34]

Evidence level 2++

Non-malignant gynaecological conditions such as pelvic inflammatory disease, fibroids, acute events in benign cysts (e.g. torsion or haemorrhage) and endometriosis can all result in an increased CA125 level.[35,36] Higher values are reported in Caucasian compared with African or Asian women.[37]

Caffeine intake, hysterectomy and smoking have been associated with lower CA125 levels in some reports.[35,37]

Evidence level 2+

Numerous benign nongynaecological conditions that cause peritoneal irritation (tuberculosis, cirrhosis, ascites, hepatitis, pancreatitis, peritonitis, pleuritis) and other primary tumours that metastasise to the peritoneum (breast, pancreas, lung, and colon cancer) can also cause an elevated CA125.[38,39]

Evidence level 1–

CA125 alone has a pooled sensitivity and specificity of 78% for differentiating benign from malignant adnexal masses, with higher values noted in postmenopausal women.[30]

Evidence level 2+

4.3.2 Other tumour markers

There is currently not enough evidence to support the routine clinical use of other tumour markers, such as human epididymis protein 4 (HE4), carcinoembryonic antigen (CEA), CDX2, cancer antigen 72-4 (CA72-4), cancer antigen 19-9 (CA19-9), alphafetoprotein (α-FP), lactate dehydrogenase (LDH) or beta-human chorionic gonadotrophin (β-hCG), to assess the risk of malignancy in postmenopausal ovarian cysts.

B

HE4

HE4 is a glycoprotein found in epididymal epithelium. Increased serum HE4 levels and expression of the *HE4* (*WFDC2*) gene occurs in ovarian cancer, as well as in lung, pancreas, breast, bladder/ureteral transitional cell and endometrial cancers.[60-63]

Evidence level 2++

HE4 is not increased in endometriosis and has fewer false-positive results with benign disease compared with CA125.[63-65]

Evidence level 2++

There are some preliminary data suggesting that HE4 is more sensitive and specific than serum CA125 for the diagnosis of ovarian cancer.[66,67] A retrospective report[66] (67 invasive and 166 benign masses) found HE4 to have a higher sensitivity (73%) compared with CA125 (43.3%) for 95% specificity in distinguishing between benign and malignant ovarian masses, and addition of HE4 to CA125 further improved sensitivity to 76.4%.

It is estimated that using HE4 instead of serum CA125 would identify an additional seven patients with cancer, with 81 fewer false-positives (assuming a 10% prevalence of undiagnosed ovarian cancer in this population) for every 1000 women referred for diagnosis of a pelvic mass.[68]

Evidence level 2+

There is some evidence to suggest that the combination of HE4 and serum CA125 is more specific but less sensitive than either marker in isolation. A prospective study[69] of 531 patients evaluated separate logistic regression algorithms for premenopausal and postmenopausal women incorporating measurement of serum CA125 and HE4 levels for the differential diagnosis of adnexal masses. The sensitivity and specificity in the postmenopausal group were 92.3% (95% CI 85.9–96.4) and 75% (95% CI 66.9–81.4) respectively.

However, HE4 is not in routine clinical use and the data on HE4 are not substantial enough to enable it to be recommended routinely instead of, or in addition to, serum CA125 at the time of writing of this guideline.

CEA, CDX2, CA72-4, CA19-9, α-FP, LDH and β-hCG

There is not enough evidence to suggest that panels including multiple tumour markers offer any further advantage in the initial assessment of ovarian cysts in postmenopausal women. All of these markers show low sensitivity and wide variation in specificity when used in isolation or in combination with CA125. The routine use of any of these tumour markers in the initial clinical setting is not recommended.[30,70-72]

Evidence level 2+

4.4   What imaging should be employed in the assessment of ovarian cysts in postmenopausal women?

4.4.1 What is the role of ultrasound scanning in categorising cysts?

A transvaginal pelvic ultrasound is the single most effective way of evaluating ovarian cysts in postmenopausal women.

A

Transabdominal ultrasound should not be used in isolation. It should be used to provide supplementary information to transvaginal ultrasound particularly when an ovarian cyst is large or beyond the field of view of transvaginal ultrasound.

A

On transvaginal scanning, the morphological description and subjective assessment of the ultrasound features should be clearly documented to allow calculation of the risk of malignancy.

C

Transvaginal ultrasound scans should be performed using multifrequency probes by trained clinicians with expertise in gynaecological imaging.

`C`

On transvaginal ultrasound, a 'simple cyst' is associated with five features:

1. round or oval shape
2. thin or imperceptible wall
3. posterior acoustic enhancement
4. anechoic fluid, and
5. absence of septations or nodules.

Evidence level 1–

Characterisation of an adnexal mass as a simple cyst is important for management. Ultrasound identification of a simple cyst establishes a benign process in 95–99% of postmenopausal women.[4,24,25]

An ovarian cyst is defined as complex in the presence of one or more features:

- complete septation (i.e. multilocular cyst)
- solid nodules
- papillary projections.

These are worrying features associated with an increased incidence of malignancy (8% for multilocular and 36–39% for lesions with solid elements).[73] A detailed ovarian cyst classification system has been developed by the consensus group from the International Ovarian Tumor Analysis (IOTA) group.[74] It is worth noting that this group included in their definition of a 'unilocular cyst', minor inner abnormalities such as an incomplete septum or less than 3 mm papilla. This is contrary to other North American studies including the Prostate, Lung, Colorectal and Ovarian (PLCO) Cancer Screening Trial.[5,75,76]

Transabdominal and transvaginal scanning are complementary and in some facilities patients are scanned using both techniques. Most of the literature regarding ultrasound assessment of postmenopausal ovarian cysts refers to the use of transvaginal ultrasound. Because of the improved resolution of transvaginal ultrasound, it should be used whenever possible and is recommended as the first-line imaging modality for assessing ovarian cysts in postmenopausal women. When an ovarian cyst is large or beyond the field of view of transvaginal sonography, transabdominal ultrasound is recommended.[40,41]

Evidence level 1+

In the UK, gynaecological pelvic ultrasound is performed by trained clinicians of various clinical backgrounds: gynaecologists, radiologists and sonographers. Pelvic ultrasound scanning is part of the RCOG curriculum in the 'Intermediate ultrasound in gynaecology' module and in radiology training curricula. In the UK, trained sonographers should have a Postgraduate Certificate or Diploma in Medical Ultrasound (or the older Diploma of Medical Ultrasound awarded by the College of Radiographers).

Subjective assessment by ultrasound remains valuable in discriminating malignant from benign ovarian masses. 'Pattern recognition' of specific ultrasound findings with more complex scoring systems can produce sensitivity and specificity equivalent to logistic regression models, especially when performed by more experienced clinicians specialising in gynaecological imaging. This could potentially reduce the number of 'unnecessary' surgical interventions. However, this evidence derives from centres with particular expertise in this field and might not be universally achievable in all clinical settings with variable expertise.[26,27,42]

Evidence level 2–

A study[23] has shown that transvaginal ultrasound may help characterise benign and malignant cysts, with a sensitivity of 89% and a specificity of 73% when using a morphology index. The findings, however, should be correlated with the history and laboratory tests. A more recent

Evidence level 2++

study[43] has shown that use of a more specific Gynaecologic Imaging Reporting and Data System (GI-RADS) scoring may increase the sensitivity to 99.1% and specificity to 85.9%.

<div style="text-align: right">Evidence level 2++</div>

In postmenopausal women, simple cysts are seen with a frequency of 5–17% and are not related to hormonal therapy or time since onset of menopause, although some have observed decreasing frequency with time after the onset of menopause.[4-7]

In a 2-year follow-up study[5] of asymptomatic postmenopausal women with simple cysts smaller than 5 cm, these cysts were shown to disappear (53%), remain static (28%), enlarge (11%), decrease (3%) or fluctuate in size (6%). Evidence from larger screening studies[8,24,31,45] found a higher rate of resolution of unilocular cysts at 70%, with only complex cysts having an increased risk of malignancy. Adnexal cysts 5 cm or smaller in postmenopausal women are rarely malignant.

<div style="text-align: right">Evidence level 2–</div>

Postmenopausal ovarian cysts with a solid component include benign ovarian tumours such as some teratomas, cystadenomas, cystadenofibromas, malignant ovarian tumours (primary and metastatic), or a torted ovary. Although ultrasound may not unequivocally distinguish malignant from benign cysts, it provides useful information. Various authors[46-49] have devised morphologic scoring systems for pelvic masses to predict ovarian malignancy based on size, internal borders, and the presence of septa, papillary projections, and echogenicity. The presence of mural nodules or septations (especially with vascular flow) suggests that the ovarian cyst is malignant. However, it is important to note that no single ultrasound finding differentiates categorically between benign and malignant ovarian masses.

<div style="text-align: right">Evidence level 2+</div>

4.4.2 What is the role of Doppler and three-dimensional ultrasound studies?

Colour flow Doppler studies are not essential for the routine initial assessment of ovarian cysts in postmenopausal women.

<div style="text-align: right">C</div>

Spectral and pulse Doppler indices should not be used routinely (resistive index, pulsatility index, peak systolic velocity, time-averaged maximum velocity) to differentiate benign from malignant ovarian cysts, as their use has not been associated with significant improvement in diagnostic accuracy over morphologic assessment by ultrasound scan.

<div style="text-align: right">B</div>

Three-dimensional ultrasound morphologic assessment does not appear to improve the diagnosis of complex ovarian cysts and its routine use is not recommended in the assessment of postmenopausal ovarian cysts.

<div style="text-align: right">B</div>

Malignant masses generally demonstrate neovascularity, with abnormal branching patterns or vessel morphology. These neovessels have lower resistance flow than native ovarian vessels. Hence, sonographic evaluation using a combination of morphologic assessment and colour flow or power Doppler imaging to detect abnormal blood flow has been proposed to assess suspicious ovarian cysts for their risk of malignancy in some studies.[77-80]

<div style="text-align: right">Evidence level 2++</div>

However, other studies[81-84] have not consistently confirmed this. In particular, they found that any small decrease in the false-positive rate (i.e. increased specificity) over ultrasonography was at the cost of a large drop in sensitivity (i.e. increased false-negative rates).

<div style="text-align: right">Evidence level 2+</div>

Studies[78,79,85] evaluating the use of spectral and pulse Doppler indices (i.e. resistive index, pulsatility index, peak systolic velocity, time-averaged maximum velocity) have generally not demonstrated any significant improvement in diagnostic accuracy over morphologic assessment by ultrasound scan. Therefore, the value of spectral Doppler analysis is very limited.

<div style="text-align: right">Evidence level 2++</div>

However, the combined use of transvaginal ultrasound with power Doppler flow mapping has been shown in the research setting to improve sensitivity and specificity compared with the use of transvaginal ultrasound alone, particularly in complex cases.[86–91] Such tests are not universally available and cannot be recommended for the routine initial assessment of ovarian cysts in postmenopausal women.

There is currently insufficient evidence to support the use of three-dimensional ultrasound scans in the assessment of ovarian cysts in postmenopausal women. The use of three-dimensional power Doppler may contribute to the differentiation between benign and malignant masses because it improves detection of central blood vessels in papillary projections or solid areas, as discussed earlier.[86–88,92,93]

4.4.3 What is the role of CT scan, MRI and other cross-sectional imaging?

CT, MRI and positron emission tomography (PET)-CT scans are not recommended for the initial evaluation of ovarian cysts in postmenopausal women.

B

There is no clear consensus regarding the need for further imaging beyond transvaginal ultrasound in the presence of apparently benign disease. At the present time, the routine use of CT and MRI for the initial assessment of postmenopausal ovarian cysts does not improve the sensitivity or specificity obtained by transvaginal sonography in the differentiation between benign and malignant cysts. The lack of clear evidence of benefit, the relative expense, the resource limitations of these modalities, and the delay in referral and surgery that can result, mean that their initial routine use cannot yet be recommended. However, these additional imaging modalities may have a place in the evaluation of more complex lesions or in the setting of suspected metastatic spread.[94,95]

4.4.3.1 CT scan

CT should not be used routinely as the primary imaging tool for the initial assessment of ovarian cysts in postmenopausal women because of its low specificity, its limited assessment of ovarian internal morphology and its use of ionising radiation.

B

If, from the clinical picture, ultrasonographic findings and tumour markers, malignant disease is suspected, a CT scan of the abdomen and pelvis should be arranged, with onward referral to a gynaecological oncology multidisciplinary team.

B

Currently, the best use of CT imaging is not to detect and characterise pelvic masses but to evaluate the abdomen for metastases when a malignant cyst is suspected based on transvaginal ultrasound images, examination and serum markers. CT is useful in selected cases when a nongynaecologic origin of an adnexal cyst is suspected, e.g. other nongynaecological retroperitoneal cystic masses. A CT scan can detect omental metastases, peritoneal implants, pelvic or para-aortic lymph node enlargement, hepatic metastases, obstructive uropathy and possibly an alternate primary cancer site, including pancreas or colon.[96–98]

Hence, there is little reason presently to obtain a CT scan for the initial assessment of postmenopausal ovarian cysts other than for cancer staging if the cyst is thought to be malignant. Then, CT scan may be indicated to stage a suspected primary ovarian cancer or to identify the primary intra-abdominal cancer (e.g. colon, gastric, pancreatic) with suspected ovarian metastases.[96–98]

4.4.3.2 MRI

MRI should not be used routinely as the primary imaging tool for the initial assessment of ovarian cysts in postmenopausal women.

<div style="text-align:right">**B**</div>

MRI should be used as the second-line imaging modality for the characterisation of indeterminate ovarian cysts when ultrasound is inconclusive.

<div style="text-align:right">**B**</div>

While assessment with MRI can improve overall sensitivity and specificity of ovarian cyst characterisation, there are inherent limitations to the more widespread use of MRI, which preclude its routine use over transvaginal ultrasonography. These are both institutional (e.g. high cost, more restricted availability) and patient-related restrictions; MRI is contraindicated in certain patients (e.g. cardiac pacemaker, cochlear implants) and can have reduced acceptance by some patients (e.g. those with claustrophobia).[94,96,99-110]

MRI should be considered for characterisation of indeterminate adnexal cysts, with identification of enhancing vegetations in cystic masses and the presence of ascites being the best indicators of malignancy. Further characterisation by MRI is also of value where an alternative diagnosis to an ovarian neoplasm is thought more likely or if, anatomically, the ovarian origin of a pelvic cyst is in doubt.[96-98]

Evidence level 2++

MRI is a valuable problem-solving tool when ultrasound is inconclusive or limited due to body habitus. MRI of the sonographically indeterminate adnexal mass can be used to guide patient care and reduce the costs of further management.

Women who clinically have a low risk of malignancy but have complex lesions on ultrasound scan are the ones who will most likely benefit from contrast-enhanced MRI. A meta-analysis,[111] which compared the incremental value of a second test to evaluate an indeterminate adnexal mass on ultrasound, found that contrast-enhanced MRI provided a greater certainty of ovarian cancer diagnosis compared with CT, Doppler ultrasound or MRI without contrast. The documented major contribution of MRI in adnexal mass evaluation is its specificity as it can provide a confident diagnosis of many benign adnexal lesions.[94,96,98-100,111-113]

Evidence level 2++

Functional MR sequences such as diffusion-weighted imaging (DWI), together with its quantitative derivative (an apparent diffusion coefficient – or ADC – map) and dynamic contrast enhanced imaging can be added to conventional sequences. DWI adds information regarding motion of water molecules within various tissues and can aid differentiation between benign and malignant pathology, with an improved accuracy rate of 95% with the combined technique in some hands. However, its ability to definitively differentiate benign from malignant adnexal masses still remains controversial, as many benign adnexal lesions can also have marked restricted diffusion. It also has more variable results in predominantly cystic lesions with small solid components/low cellularity or more well-differentiated tumours with lower cell turnover. Dynamic contrast enhanced imaging is still mostly limited to research studies and not yet applicable to widespread clinical usage in ovarian cyst characterisation.[99-110]

4.4.3.3 PET-CT scan

Current data do not support the routine use of PET-CT scanning in the initial assessment of postmenopausal ovarian cysts. Data suggest there is no clear advantage over transvaginal ultrasonography.

<div style="text-align:right">**C**</div>

PET-CT scanning is currently not recommended in the assessment of ovarian cysts in postmenopausal women. It is equally not advocated in the diagnosis or initial staging of suspected ovarian cancer. One study[114] showed the sensitivity and specificity of PET-CT in evaluating suspicious ovarian cysts in asymptomatic females at only 58% and 76% respectively. However, PET-CT may play a role in women with a known history of malignancy who present for evaluation of an adnexal mass to identify other sites of disease, but this is outwith the scope of this guideline.[114-116]

Evidence level 2+

5. Initial assessment and estimation of the risk of malignancy

5.1 Which RMI should be used?

The 'RMI I' is the most utilised, widely available and validated effective triaging system for women with suspected ovarian cancer.

`A`

Although a RMI I score with a threshold of 200 (sensitivity 78%, specificity 87%) is recommended to predict the likelihood of ovarian cancer and to plan further management, some centres utilise an equally acceptable threshold of 250 with a lower sensitivity (70%) but higher specificity (90%).

`A`

CT of the abdomen and pelvis should be performed for all postmenopausal women with ovarian cysts who have a RMI I score greater than or equal to 200, with onward referral to a gynaecological oncology multidisciplinary team.

`B`

It is recommended that a 'risk of malignancy index' should be used to guide the management of postmenopausal women with ovarian cysts, as an effective way of triaging these women into those who are at low or high risk of malignancy, and who hence may be managed by a general gynaecologist, or in a cancer unit or cancer centre.[117,118]

Evidence level 1+

The original RMI I was first described by Jacobs et al. in 1990.[28] Modifications have since been attempted into RMI II,[117] RMI III[118] and RMI IV,[119] but with no clinical benefit. The original RMI I remains the most utilised, widely available and validated effective scoring system.

Evidence level 2++

5.1.1 Calculation of the RMI I

The RMI I combines three presurgical features. It is a product of the serum CA125 level (iu/ml); the menopausal status (M); and an ultrasound score (U) as follows: RMI = U × M × CA125.

- The ultrasound result is scored 1 point for each of the following characteristics: multilocular cysts, solid areas, metastases, ascites and bilateral lesions. U = 0 (for an ultrasound score of 0), U = 1 (for an ultrasound score of 1), U = 3 (for an ultrasound score of 2–5).
- The menopausal status is scored as 1 = premenopausal and 3 = postmenopausal. This guideline is directed at postmenopausal women and therefore all will be allocated the same score of 3 for menopausal status.
- Serum CA125 is measured in iu/ml and can vary between zero and hundreds or even thousands of units.

A systematic review[120] of diagnostic studies concluded that the RMI I was the most effective for women with suspected ovarian malignancy. The pooled sensitivity and specificity in the prediction of ovarian malignancies was 78% (95% CI 71–85%) and 87% (95% CI 83–91%) respectively for a RMI I cut-off of 200.

Evidence level 1++

Although a RMI threshold of 200 is recommended, benign conditions may cause elevation of the RMI score and early malignancy may not. Those women who are at low risk of malignancy also need to be triaged into those where the risk of malignancy is sufficiently low to allow conservative management and those who still require intervention of some form.

When ovarian malignancy is considered likely based on clinical assessment and a RMI I score greater than or equal to the threshold of 200, cross-sectional imaging in secondary care, in the form of a CT scan of the abdomen and pelvis, is indicated to help assess the extent of disease and to help exclude alternative diagnoses, with onward referral to a gynaecological oncology multidisciplinary team. Clinical acumen has to be used to decide on further appropriate management of the woman, including the location of prospective surgery.[121]

Evidence level 1+

It should be appreciated, however, that no currently available tests are perfect, offering 100% specificity and sensitivity. It is also difficult to correlate a particular RMI I score to an absolute risk of malignancy. However, women could be counselled that RMI scores of less than 25, between 25 and 250, and greater than 250 carry a risk of cancer of less than 3%, around 20%, and around 75% respectively, based on historical validation data.[122]

Evidence level 2+

The NICE guideline[1] on ovarian cancer recommends that the RMI I score should be calculated for women with suspected ovarian malignancy and used to guide the woman's management. The NICE Guideline Development Group[68] felt that a RMI I cut-off of 250 should be used because 'this would ensure access to specialist centres while not overburdening them with benign disease (and the additional costs associated with this)'. Using a cut-off point of 250, a sensitivity of 70% and specificity of 90% can be achieved. Thus, the great majority of women with ovarian cancer will be dealt with by gynaecological oncologists in cancer centres, with only a small number of referrals of women with benign conditions. As most of the cysts are likely to be benign, gynaecologists in units at a more local level will perform the majority of surgery.

Evidence level 1++

The more recent SIGN guideline[2] on the management of epithelial ovarian cancer endorsed the use of the originally described cut-off value of 200 to guide further management. The pooled sensitivity and specificity in the prediction of ovarian malignancies was 78% and 87% respectively for a RMI I score of 200. It was felt that the value of the cut-off score used affected the sensitivity of RMI I relative to the specificity; a low cut-off score (i.e. 200) could mean that some women who did not have ovarian cancer would be unnecessarily referred for specialist consultation and treatment in a gynaecological oncology setting. Although most ovarian cysts in postmenopausal women will be benign, a higher cut-off score (i.e. 250) could mean that some women who did have ovarian cancer would not be identified nor referred for specialist treatment under a gynaecological oncologist's care, possibly compromising their outcomes.

In light of the existing best evidence and literature, a RMI I cut-off value of 200 to initiate a CT scan and onward referral to a gynaecological oncology multidisciplinary team meeting for further evaluation should be recommended. Although a RMI cut-off of 200 has been used for the production of this guideline and to produce the clinical pathways and guidance, the RCOG acknowledge the fact that some centres will use a different cut-off of 250 in their local protocols from an organisational point of view and in agreement with national guidelines, and recognise the pros and cons of each cut-off used.

5.2   What other scoring systems are available and when should they be used?

Other scoring systems are described. OVA1® and Risk of Malignancy Algorithm (ROMA) require specific assays which may make routine use impractical. The IOTA classification, which is based on specific ultrasound expertise, has comparable sensitivity and specificity to RMI and forms an alternative for those experienced in this technique.

A

5.2.1 IOTA group simple ultrasound rules and logistic regression model LR2

Simple ultrasound rules were derived from the IOTA group data to help classify masses as benign (B-rules) or malignant (M-rules). Using these morphological rules, the reported sensitivity was 95% and the specificity was 91%, with a positive likelihood ratio of 10.37 and a negative likelihood ratio of 0.06. Women with an ovarian mass with any of the M-rules ultrasound findings should be referred to a gynaecological oncology service. If the ovarian cysts are not clearly classifiable from these rules, further investigation by a specialist in gynaecological ultrasound is appropriate. Triaging women using the IOTA logistic regression model LR2 (a six-variable prediction model) has been proposed as an alternative to RMI-based protocols, with the suggestion that the IOTA protocol may avoid major surgery for more women with benign cysts, while still appropriately referring more women with a malignant cyst to a gynaecological oncologist. Data about the use of LR2 are still emerging and it cannot be recommended for routine clinical use as yet.[74,123-129]

Evidence level 1+

Table 1. IOTA group simple ultrasound rules[124]

B-rules	M-rules
Unilocular cysts	Irregular solid tumour
Presence of solid components where the largest solid component < 7 mm	Ascites
Presence of acoustic shadowing	At least four papillary structures
Smooth multilocular tumour with largest diameter < 100 mm	Irregular multilocular solid tumour with largest diameter ≥ 100 mm
No blood flow on colour Doppler	Prominent blood flow on colour Doppler

5.2.2 ROMA

ROMA is a quantitative test using CA125, HE4 concentration and menopausal status to calculate the risk of ovarian cancer. A numerical score is obtained based on an algorithmic equation calculation, with a cut-off value of 2.27 representing a high risk of malignancy. ROMA must be interpreted in conjunction with an independent clinical and radiological assessment and is not intended to be a screening or a standalone diagnostic assay. ROMA calculation requires the use of special assays for CA125 and HE4. Overall, it has a sensitivity of 89% and a specificity of 75%. Although ROMA is promising for distinguishing epithelial ovarian cancer from benign ovarian cysts, HE4 is not in routine clinical use and the data on HE4 are not substantial enough to recommend its routine use instead of, or in addition to, serum CA125 at the time of writing of this guideline. Thus, ROMA utilisation in routine clinical setting requires further evaluation.[69,130-133]

Evidence level 1+

5.2.3 OVA1®

OVA1® (Vermillion, Inc., Austin, Texas) is a quantitative assay measuring five serum proteins (CA125, transthyretin [prealbumin], apolipoprotein A1, beta-2-microglobulin and transferrin) and combining them into a numerical score. It requires the use of specific assays and special software (OvaCalc®) to enter the results manually. Using a special algorithm, a numerical score is calculated (range 0.0–10.0), with a value higher than 4.4 being indicative of a high risk of malignancy in postmenopausal women. Although OVA1® has a high sensitivity, it shows a lower specificity and positive predictive value than the RMI.[134-137]

Evidence level 1+

6. How do you manage ovarian cysts in postmenopausal women?

6.1 What are the different management options and eligibility criteria?

The clinician must try to differentiate cysts that are most likely to be benign from those that are likely to be malignant based on the clinical assessment and RMI. A decision can then be made regarding the most appropriate management options. Cysts with a low likelihood of malignancy can often be managed conservatively. Selected cases with a RMI of less than 200 can be managed surgically by laparoscopic salpingo-oophorectomy after discussion with the patient. Conversely, those cysts that are likely to be malignant are best managed with further imaging in the form of a CT scan and referral to a gynaecological oncologist.

6.1.1 Do all postmenopausal women with ovarian cysts require surgical evaluation and is there a role for conservative management?

Asymptomatic, simple, unilateral, unilocular ovarian cysts, less than 5 cm in diameter, have a low risk of malignancy. In the presence of normal serum CA125 levels, these cysts can be managed conservatively, with a repeat evaluation in 4–6 months. It is reasonable to discharge these women from follow-up after 1 year if the cyst remains unchanged or reduces in size, with normal CA125, taking into consideration a woman's wishes and surgical fitness.

D

If a woman is symptomatic, further surgical evaluation is necessary (see section 6.1.2).

✓

A woman with a suspicious or persistent complex adnexal mass needs surgical evaluation (see section 6.1.2).

✓

Clinicians should discuss the pros and cons of conservative versus surgical management in women at low risk of malignancy (RMI I less than 200).

Numerous studies[45,76,84,138-149] have looked at the risk of malignancy in ovarian cysts, comparing ultrasound morphology with either histology at subsequent surgery or by close follow-up of those women managed conservatively. The risk of malignancy in these studies of simple cysts that are less than 5 cm, unilateral, unilocular and echo-free with no solid parts or papillary formations is less than 1%. In addition, a study[45] reported that more than 50% of these simple cysts might resolve spontaneously within 3 months.

Of a cohort of 15 735 postmenopausal women from the intervention arm of the PLCO Cancer Screening Trial[5] through 4 years of transvaginal ultrasound screening, simple cysts were seen in 14% of women the first time that their ovaries were visualised. The 1-year incidence of new simple cysts was 8%. Among ovaries with one simple cyst at the first screen, 54% retained one simple cyst and 32% had no cyst 1 year later. Simple cysts did not increase the risk of subsequent invasive ovarian cancer. Most cysts appeared stable or resolved by the next annual examination.

Evidence level 2++

Thus, it is reasonable to manage these simple cysts conservatively: with a follow-up assessment of serum CA125 and a repeat ultrasound scan. The ideal frequency of repeat imaging is yet to be determined. A reasonable proposed interval is 4–6 months. This, of course, depends upon the views and symptoms of the woman, her surgical fitness and on the clinical assessment. It is reasonable to discharge these women from follow-up after 1 year if the cyst remains unchanged or reduces in size, with normal CA125.[111,150,151]

Evidence level 2–

Some women requiring surgical intervention are at substantial risk of perioperative morbidity and mortality. In such instances, repeat imaging often is safer than immediate operative intervention, although the frequency of repeat imaging has not been determined.

6.1.2 What are the available surgical options?

Women who do not fit the criteria for conservative management should be offered surgical treatment in the most suitable location and set-up and by the most suitable surgeon as determined by the RMI. Initial surgical management options that have been assessed include imaging-guided aspiration of the cyst, laparoscopy and laparotomy.

6.1.2.1 What is the role of aspiration of ovarian cysts in postmenopausal women?

Aspiration is not recommended for the management of ovarian cysts in postmenopausal women except for the purposes of symptom control in women with advanced malignancy who are unfit to undergo surgery or further intervention.

	B

Aspiration of an ovarian cyst in a postmenopausal woman is not recommended. Firstly, diagnostic cytological examination of ovarian cyst fluid is poor at distinguishing between benign and malignant tumours, with sensitivities in most studies of around 25%.[152-157]

Evidence level 1+

In addition, even when a benign cyst is aspirated, the procedure is often not therapeutic. Approximately 25% of cysts in postmenopausal women will recur within 1 year of the procedure.[158]

Evidence level 2+

Finally, aspiration of a malignant cyst may induce spillage and seeding of cancer cells into the peritoneal cavity, thereby adversely affecting the stage and prognosis. There have been many cases of aspirated malignant masses recurring along the needle track through which the aspiration was done. Furthermore, there is strong evidence that spillage from a malignant cyst has an unfavourable impact on overall and disease-free survival of stage I cancer patients compared with patients from whom tumours have been removed intact.[159-163]

Evidence level 2++

Aspiration, therefore, has no role in the management of asymptomatic ovarian cysts in postmenopausal women. An exception exists for those symptomatic women who are medically unfit to undergo surgery or further intervention. In these women, aspiration will provide relief of their symptoms, albeit temporarily.[164,165]

Evidence level 2+

6.1.2.2 Could postmenopausal ovarian cysts be managed by laparoscopy?

Women with a RMI I of less than 200 (i.e. at low risk of malignancy) are suitable for laparoscopic management.

	B

Laparoscopic management of ovarian cysts in postmenopausal women should be undertaken by a surgeon with suitable experience.

	✓

Laparoscopic management of ovarian cysts in postmenopausal women should comprise bilateral salpingo-oophorectomy rather than cystectomy.

	C

Women undergoing laparoscopic salpingo-oophorectomy should be counselled preoperatively that a full staging laparotomy will be required if evidence of malignancy is revealed.

	✓

Where possible, the surgical specimen should be removed without intraperitoneal spillage in a laparoscopic retrieval bag via the umbilical port. This results in less postoperative pain and a quicker retrieval time than when using lateral ports of the same size. The transvaginal extraction of the specimen is also acceptable, if the surgeon has the available expertise.

	B

The laparoscopic management of benign adnexal masses is well established. However, when managing ovarian cysts in postmenopausal women, it should be remembered that the main reason for operating is to exclude or to assess a suspected ovarian malignancy. If an ovarian malignancy is present, then the appropriate management in the postmenopausal woman is to perform a laparotomy and a total abdominal hysterectomy, bilateral salpingo-oophorectomy and full staging procedure. The laparoscopic approach should therefore be reserved for those women who are not eligible for conservative management but still have a relatively low risk of malignancy. A suitably experienced surgeon may operate laparoscopically on women who fall below the RMI I cut-off of less than 200.[1,2,68]

Evidence level 1–

In postmenopausal women, the appropriate laparoscopic treatment for an ovarian cyst that is not suited for conservative management is salpingo-oophorectomy, with removal of the ovary intact in a retrieval bag without cyst rupture into the peritoneal cavity. This is the case even when the risk of malignancy is low. In most cases this is likely to be a bilateral salpingo-oophorectomy, but this will be determined by the wishes of the woman. The decision to remove both ovaries should be undertaken following discussion with the woman. There is the risk of cyst rupture during cystectomy and, as described above, cyst rupture into the peritoneal cavity may have an unfavourable impact on disease-free survival in the small proportion of cases with an ovarian cancer.[1,2,68]

If evidence of malignancy is revealed during the operation, or at final histology, women should be made aware that a full staging laparotomy will be required.

Removing tissue in a laparoscopic retrieval bag via the umbilical port has been investigated in a randomised and large prospective trial.[166] Removal of benign ovarian masses via the umbilical port should be utilised where possible as this results in less postoperative pain and a quicker retrieval time. Avoidance of extending accessory ports is beneficial in reducing postoperative pain, as well as reducing incidence of incisional hernia and incidence of epigastric vessel injury. It also leads to improved cosmesis.[166-168]

Evidence level 2++

Although not widespread practice in the UK, a transvaginal approach for specimen removal after laparoscopic resection of adnexal masses has been found to offer some advantage in terms of postoperative pain compared with transumbilical retrieval.[169,170] In experienced hands, transvaginal specimen retrieval after operative laparoscopy represents a safe, feasible, and applicable technique. Further research is needed to assess the real advantages of this natural orifice extraction procedure.

6.1.2.3 When should laparotomy be undertaken?

All ovarian cysts that are suspicious of malignancy in a postmenopausal woman, as indicated by a RMI I greater than or equal to 200, CT findings, clinical assessment or findings at laparoscopy, require a full laparotomy and staging procedure.

D

If a malignancy is revealed during laparoscopy or from subsequent histology, it is recommended that the woman be referred to a cancer centre for further management.

✓

Women who are at high risk of malignancy, as calculated using the RMI (greater than or equal to 200), are likely to need a laparotomy and full staging procedure as their primary surgery. In addition to the calculated risk of malignancy, other factors such as any other medical conditions affecting the risk of surgery will affect the decision as to whether a woman is able to undergo surgery, what type of surgery is performed and where this takes place.[1,2]

Evidence level 4

If an ovarian cancer is discovered during laparoscopic surgery or on histology, a subsequent full staging procedure is likely to be required. Secondary surgery should be performed as soon as feasible. It is important to consider borderline ovarian tumours as a histological diagnosis when undertaking any surgery for ovarian masses. When such a histological diagnosis is made or strongly suspected, referral to a gynaecological oncology centre is recommended. Preoperative diagnosis can be difficult with radiological and serum markers being relatively insensitive, especially in their differentiation from stage I ovarian epithelial cancers. Although up to 20% of borderline ovarian tumours appear as simple cysts on ultrasonography, the majority of such tumours will have suspicious ultrasonographic finding.[2,162,171]

Evidence level 2++

The staging laparotomy should ideally be performed through a midline incision by an appropriately trained surgeon working as part of a multidisciplinary team in a cancer centre and should include:[2,171]

- laparotomy with clear documentation
- cytology – ascites or washings
- total abdominal hysterectomy, bilateral salpingo-oophorectomy and omentectomy
- biopsies from any suspicious areas.

Evidence level 2–

Some centres may make decisions about the extent of surgery on the basis of frozen section, according to local cancer centre protocol, and others may alter the timing of surgery in relation to chemotherapy in advanced cases, particularly with the advent of neoadjuvant chemotherapy.[2] The laparotomy and staging procedure may include bilateral selective pelvic and para-aortic lymphadenectomy. Further details of the surgical management of ovarian cancer are beyond the scope of this guideline.

Evidence level 2+

6.2   *Where should postmenopausal women with ovarian cysts be managed?*

The appropriate location for the management should reflect the structure of cancer care in the UK.

D

Mean survival time for women with ovarian malignancy is significantly improved when managed within a specialist gynaecological oncology service. Hence early diagnosis and referral is important. As the risk of malignancy increases, the appropriate location for management changes. Therefore, while women with a low risk of malignancy (RMI I less than 200) may be managed in a general gynaecology or cancer unit, those who are at higher risk (RMI I greater than or equal to 200 and suspicious CT findings) should be discussed by a multidisciplinary team.[15,172-174]

Evidence level 2+

6.3   *Who should manage ovarian cysts in postmenopausal women?*

While a general gynaecologist might manage women with a low risk of malignancy (RMI I less than 200) in a general gynaecology or cancer unit, women who are at higher risk should be managed in a cancer centre by a trained gynaecological oncologist, unless the multidisciplinary team review is not supportive of a high probability of ovarian malignancy.

D

The prognosis for women with ovarian cancer is improved when the entire tumour is removed at surgery. Optimal surgical cytoreduction and appropriate staging is more likely to be achieved by a trained gynaecological oncologist in a cancer centre setting. However, the prevalence of ovarian cysts in the postmenopausal population and the increase in their diagnosis means that it would not be feasible for all women with ovarian cysts that require surgery to be referred to a cancer centre.

Women need to be triaged so that a gynaecological oncologist in a cancer centre operates on those women with an elevated RMI where the multidisciplinary team review is supportive of a high risk of ovarian malignancy. When the RMI is elevated but the multidisciplinary team review is not suggestive of ovarian malignancy, a lead clinician in a cancer unit can perform the surgery. Women at low risk may be operated on by a general gynaecologist or offered conservative management. The high specificity and sensitivity of the RMI I (see section 5.1) makes it an ideal and simple way of triaging women for this purpose.[15,172-175]

Evidence level 2+

7.   Recommendations for future research

- Determine the optimum RMI I threshold that should be applied in secondary care to guide the management of women with suspected ovarian cancer.
- Define the Minimum Data Sets for postmenopausal women with ovarian cysts.
- New tumour markers should continue to undergo evaluation as diagnostic tests as they are identified, using appropriate methodological standards, with more direct comparisons of alternative tests.
- Additional external validation of scoring systems in new populations is required before widespread adaptation can be recommended, with attention paid to adequate sample size.
- Follow-up studies, with clear definitions for 'benign' lesions, clear protocols for follow-up and documentation of loss to follow-up, are needed.
- Data on adverse outcomes from various surgical settings are needed. The risks of diagnostic laparoscopy or laparotomy, particularly in asymptomatic women who ultimately prove to have a benign lesion, are unclear.

8.   Auditable topics

- Proportion of women with a RMI I score of 200 or greater referred to a specialist gynaecological cancer multidisciplinary team (100%).
- Proportion of women with a RMI I score greater than or equal to 200 who, following ultrasound scan, receive a CT scan of the abdomen and pelvis as the initial staging investigation and are subsequently offered staging surgery (100%).
- Proportion of women who, following surgery for a presumed benign cyst in a general gynaecology setting (RMI I less than 200), turn out to have a diagnosis of malignant disease (i.e. false-negative rate) (less than 25%).
- Proportion of women who, following surgery for a presumed high risk of malignancy cyst in a specialised gynaecology oncology setting (RMI I greater than or equal to 200), turn out to have a diagnosis of benign disease (i.e. false-positive rate) (less than 15%).

9.   Useful links and support groups

- Cancer Research UK. *Can ovarian cysts become cancerous?* [http://www.cancerresearchuk.org/about-cancer/cancers-in-general/cancer-questions/can-ovarian-cysts-become-cancerous].
- NHS Choices. *Ovarian cyst* [http://www.nhs.uk/conditions/ovarian-cyst/Pages/Introduction.aspx].
- Women's Health Concern. *Ovarian cysts* [http://www.womens-health-concern.org/help-and-advice/factsheets/ovarian-cysts/].

References

1. National Institute for Health and Care Excellence. *Ovarian cancer: The recognition and initial management of ovarian cancer*. NICE clinical guideline 122. Manchester: NICE; 2011.

2. Scottish Intercollegiate Guidelines Network. *Management of epithelial ovarian cancer*. SIGN publication no. 135. Edinburgh: SIGN; 2013.

3. Hartge P, Hayes R, Reding D, Sherman ME, Prorok P, Schiffman M, et al. Complex ovarian cysts in postmenopausal women are not associated with ovarian cancer risk factors: preliminary data from the Prostate, Lung, Colon, and Ovarian Cancer Screening Trial. *Am J Obstet Gynecol* 2000;183: 1232–7.

4. Dørum A, Blom GP, Ekerhovd E, Granberg S. Prevalence and histologic diagnosis of adnexal cysts in postmenopausal women: an autopsy study. *Am J Obstet Gynecol* 2005;192: 48–54.

5. Greenlee RT, Kessel B, Williams CR, Riley TL, Ragard LR, Hartge P, et al. Prevalence, incidence, and natural history of simple ovarian cysts among women >55 years old in a large cancer screening trial. *Am J Obstet Gynecol* 2010;202: 373.e1–9.

6. Zalud I, Busse R, Kurjak BF. Asymptomatic simple ovarian cyst in postmenopausal women: syndrome of 'visible ovary'. *Donald School J Ultrasound Obstet Gynecol* 2013;7:182–6.

7. Healy DL, Bell R, Robertson DM, Jobling T, Oehler MK, Edwards A, et al. Ovarian status in healthy postmenopausal women. *Menopause* 2008;15:1109–14.

8. Levine D, Brown DL, Andreotti RF, Benacerraf B, Benson CB, Brewster WR, et al.; Society of Radiologists in Ultrasound. Management of asymptomatic ovarian and other adnexal cysts imaged at US: Society of Radiologists in Ultrasound consensus conference statement. *Ultrasound Q* 2010;26: 121–31.

9. Sharma A, Apostolidou S, Burnell M, Campbell S, Habib M, Gentry-Maharaj A, et al. Risk of epithelial ovarian cancer in asymptomatic women with ultrasound-detected ovarian masses: a prospective cohort study within the UK collaborative trial of ovarian cancer screening (UKCTOCS). *Ultrasound Obstet Gynecol* 2012;40:338–44.

10. Canis M, Botchorishvili R, Manhes H, Wattiez A, Mage G, Pouly JL, et al. Management of adnexal masses: role and risk of laparoscopy. *Semin Surg Oncol* 2000;19:28–35.

11. Yuen PM, Yu KM, Yip SK, Lau WC, Rogers MS, Chang A. A randomized prospective study of laparoscopy and laparotomy in the management of benign ovarian masses. *Am J Obstet Gynecol* 1997;177:109–14.

12. Panici PB, Muzii L, Palaia I, Manci N, Bellati F, Plotti F, et al. Minilaparotomy versus laparoscopy in the treatment of benign adnexal cysts: a randomized clinical study. *Eur J Obstet Gynecol Reprod Biol* 2007;133:218–22.

13. Fanfani F, Fagotti A, Ercoli A, Bifulco G, Longo R, Mancuso S, et al. A prospective randomized study of laparoscopy and minilaparotomy in the management of benign adnexal masses. *Hum Reprod* 2004;19:2367–71.

14. Quinlan DJ, Townsend DE, Johnson GH. Safe and cost-effective laparoscopic removal of adnexal masses. *J Am Assoc Gynecol Laparosc* 1997;4:215–18.

15. Vernooij F, Heintz P, Witteveen E, van der Graaf Y. The outcomes of ovarian cancer treatment are better when provided by gynecologic oncologists and in specialized hospitals: a systematic review. *Gynecol Oncol* 2007;105: 801–12.

16. Bankhead CR, Kehoe ST, Austoker J. Symptoms associated with diagnosis of ovarian cancer: a systematic review. *BJOG* 2005;112:857–65.

17. Bankhead CR, Collins C, Stokes-Lampard H, Rose P, Wilson S, Clements A, et al. Identifying symptoms of ovarian cancer: a qualitative and quantitative study. *BJOG* 2008;115:1008–14.

18. Bell R, Petticrew M, Luengo S, Sheldon TA. Screening for ovarian cancer: a systematic review. *Health Technol Assess* 1998;2(2).

19. Bast RC Jr, Feeney M, Lazarus H, Nadler LM, Colvin RB, Knapp RC. Reactivity of a monoclonal antibody with human ovarian carcinoma. *J Clin Invest* 1981;68:1331–7.

20. Bast RC Jr, Klug TL, St John E, Jenison E, Niloff JM, Lazarus H, et al. A radioimmunoassay using a monoclonal antibody to monitor the course of epithelial ovarian cancer. *N Engl J Med* 1983;309:883–7.

21. Bon GG, Kenemans P, Verstraeten R, van Kamp GJ, Hilgers J. Serum tumor marker immunoassays in gynecologic oncology: establishment of reference values. *Am J Obstet Gynecol* 1996;174:107–14.

22. Alagoz T, Buller RE, Berman M, Anderson B, Manetta A, DiSaia P. What is a normal CA125 level? *Gynecol Oncol* 1994; 53:93–7.

23. DePriest PD, Varner E, Powell J, Fried A, Puls L, Higgins R, et al. The efficacy of a sonographic morphology index in identifying ovarian cancer: a multi-institutional investigation. *Gynecol Oncol* 1994;55:174–8.

24. Modesitt SC, Pavlik EJ, Ueland FR, DePriest PD, Kryscio RJ, van Nagell JR Jr. Risk of malignancy in unilocular ovarian cystic tumors less than 10 centimeters in diameter. *Obstet Gynecol* 2003;102:594–9.

25. Brown DL, Dudiak KM, Laing FC. Adnexal masses: US characterization and reporting. *Radiology* 2010;254:342–54.

26. Yazbek J, Raju SK, Ben-Nagi J, Holland TK, Hillaby K, Jurkovic D. Effect of quality of gynaecological ultra-sonography on management of patients with suspected ovarian cancer: a randomised controlled trial. *Lancet Oncol* 2008;9:124–31.

27. Van Gorp T, Veldman J, Van Calster B, Cadron I, Leunen K, Amant F, et al. Subjective assessment by ultrasound is superior to the risk of malignancy index (RMI) or the risk of ovarian malignancy algorithm (ROMA) in discriminating benign from malignant adnexal masses. *Eur J Cancer* 2012;48:1649–56.

28. Jacobs I, Oram D, Fairbanks J, Turner J, Frost C, Grudzinskas JG. A risk of malignancy index incorporating CA 125, ultrasound and menopausal status for the accurate preoperative diagnosis of ovarian cancer. *Br J Obstet Gynaecol* 1990;97:922–9.

29. Dodge JE, Covens AL, Lacchetti C, Elit LM, Le T, Devries-Aboud M, et al.; Gynecology Cancer Disease Site Group. Preoperative identification of a suspicious adnexal mass: a systematic review and meta-analysis. *Gynecol Oncol* 2012;126:157–66.

30. Myers ER, Bastian LA, Havrilesky LJ, Kulasingam SL, Terplan MS, Cline KE, et al. Management of adnexal mass. *Evid Rep Technol Assess (Full Rep)* 2006;(130):1–145.

31. Stany MP, Maxwell GL, Rose GS. Clinical decision making using ovarian cancer risk assessment. *AJR Am J Roentgenol* 2010;194:337–42.

32. Pérez-López FR, Chedraui P, Troyano-Luque JM. Peri- and post-menopausal incidental adnexal masses and the risk of sporadic ovarian malignancy: new insights and clinical management. *Gynecol Endocrinol* 2010;26:631–43.

33. Bonfrer JM, Korse CM, Verstraeten RA, van Kamp GJ, Hart GA, Kenemans P. Clinical evaluation of the Byk LIA-mat CA125 II assay: discussion of a reference value. *Clin Chem* 1997;43: 491–7.

34. Zurawski VR Jr, Orjaseter H, Andersen A, Jellum E. Elevated serum CA 125 levels prior to diagnosis of ovarian neoplasia: relevance for early detection of ovarian cancer. *Int J Cancer* 1988;42:677–80.

35. Green PJ, Ballas SK, Westkaemper P, Schwartz HG, Klug TL, Zurawski VR Jr. CA 19-9 and CA 125 levels in the sera of normal blood donors in relation to smoking history. *J Natl Cancer Inst* 1986;77:337–41.

36. Tuxen MK, Sölétormos G, Petersen PH, Schiøler V, Dombernowsky P. Assessment of biological variation and analytical imprecision of CA 125, CEA, and TPA in relation to monitoring of ovarian cancer. *Gynecol Oncol* 1999;74:12–22.

37. Pauler DK, Menon U, McIntosh M, Symecko HL, Skates SJ, Jacobs IJ. Factors influencing serum CA125II levels in healthy postmenopausal women. *Cancer Epidemiol Biomarkers Prev* 2001;10:489–93.

38. Jacobs I, Bast RC Jr. The CA 125 tumour-associated antigen: a review of the literature. *Hum Reprod* 1989;4:1–12.

39. Grover S, Koh H, Weideman P, Quinn MA. The effect of the menstrual cycle on serum CA 125 levels: a population study. *Am J Obstet Gynecol* 1992;167:1379–81.

40. Leibman AJ, Kruse B, McSweeney MB. Transvaginal sonography: comparison with transabdominal sonography in the diagnosis of pelvic masses. *AJR Am J Roentgenol* 1988; 151:89–92.

41. American College of Obstetricians and Gynecologists. Management of adnexal masses. ACOG Practice Bulletin No. 83. *Obstet Gynecol* 2007;110:201–14.

42. Levine D, Asch E, Mehta TS, Broder J, O'Donnell C, Hecht JL. Assessment of factors that affect the quality of performance and interpretation of sonography of adnexal masses. *J Ultrasound Med* 2008;27:721–8.

43. Amor F, Alcázar JL, Vaccaro H, León M, Iturra A. GI-RADS reporting system for ultrasound evaluation of adnexal masses in clinical practice: a prospective multicenter study. *Ultrasound Obstet Gynecol* 2011;38:450–5.

44. Valentin L, Ameye L, Savelli L, Fruscio R, Leone FP, Czekierdowski A, et al. Adnexal masses difficult to classify as benign or malignant using subjective assessment of gray-scale and Doppler ultrasound findings: logistic regression models do not help. *Ultrasound Obstet Gynecol* 2011;38: 456–65.

45. Levine D, Gosink BB, Wolf SI, Feldesman MR, Pretorius DH. Simple adnexal cysts: the natural history in postmenopausal women. *Radiology* 1992;184:653–9.

46. Kurjak A, Predani M. New scoring system for prediction of ovarian malignancy based on transvaginal color Doppler sonography. *J Ultrasound Med* 1992;11:631–8.

47. Timor-Tritsch IE, Lerner JP, Monteagudo A, Santos R. Transvaginal ultrasonographic characterization of ovarian masses by means of color flow-directed Doppler measurements and a morphologic scoring system. *Am J Obstet Gynecol* 1993;168:909–13.

48. Amor F, Vaccaro H, Alcázar JL, León M, Craig JM, Martinez J. Gynecologic imaging reporting and data system: a new proposal for classifying adnexal masses on the basis of sonographic findings. *J Ultrasound Med* 2009;28:285–91.

49. Lucidarme O, Akakpo JP, Granberg S, Sideri M, Levavi H, Schneider A, et al.; Ovarian HistoScanning Clinical Study Group. A new computer-aided diagnostic tool for non-invasive characterisation of malignant ovarian masses: results of a multicentre validation study. *Eur Radiol* 2010; 20:1822–30.

50. Goff BA, Mandel LS, Melancon CH, Muntz HG. Frequency of symptoms of ovarian cancer in women presenting to primary care clinics. *JAMA* 2004;291:2705–12.

51. Goff BA, Lowe KA, Kane JC, Robertson MD, Gaul MA, Andersen MR. Symptom triggered screening for ovarian cancer: a pilot study of feasibility and acceptability. *Gynecol Oncol* 2012;124:230–5.

52. Department of Health. *Key messages for ovarian cancer for health professionals*. [London]: DH; 2009.

53. Padilla LA, Radosevich DM, Milad MP. Accuracy of the pelvic examination in detecting adnexal masses. *Obstet Gynecol* 2000;96:593–8.

54. Ueland FR, DePriest PD, DeSimone CP, Pavlik EJ, Lele SM, Kryscio RJ, et al. The accuracy of examination under anesthesia and transvaginal sonography in evaluating ovarian size. *Gynecol Oncol* 2005;99:400–3.

55. Padilla LA, Radosevich DM, Milad MP. Limitations of the pelvic examination for evaluation of the female pelvic organs. *Int J Gynaecol Obstet* 2005;88:84–8.

56. Gadducci A, Ferdeghini M, Prontera C, Moretti L, Mariani G, Bianchi R, et al. The concomitant determination of different tumor markers in patients with epithelial ovarian cancer and benign ovarian masses: relevance for differential diagnosis. *Gynecol Oncol* 1992;44:147–54.

57. Zorn KK, Tian C, McGuire WP, Hoskins WJ, Markman M, Muggia FM, et al. The prognostic value of pretreatment CA 125 in patients with advanced ovarian carcinoma: a Gynecologic Oncology Group study. *Cancer* 2009;115:1028–35.

58. Lu D, Kuhn E, Bristow RE, Giuntoli RL II, Kjær SK, Shih Ie-M, et al. Comparison of candidate serologic markers for type I and type II ovarian cancer. *Gynecol Oncol* 2011;122:560–6.

59. Donaldson ES, van Nagell JR Jr, Pursell S, Gay EC, Meeker WR, Kashmiri R, et al. Multiple biochemical markers in patients with gynecologic malignancies. *Cancer* 1980;45:948–53.

60. Drapkin R, von Horsten HH, Lin Y, Mok SC, Crum CP, Welch WR, et al. Human epididymis protein 4 (HE4) is a secreted glycoprotein that is overexpressed by serous and endometrioid ovarian carcinomas. *Cancer Res* 2005; 65:2162–9.

61. Galgano MT, Hampton GM, Frierson HF Jr. Comprehensive analysis of HE4 expression in normal and malignant human tissues. *Mod Pathol* 2006;19:847–53.

62. Grisaru D, Hauspy J, Prasad M, Albert M, Murphy KJ, Covens A, et al. Microarray expression identification of differentially expressed genes in serous epithelial ovarian cancer compared with bulk normal ovarian tissue and ovarian surface scrapings. *Oncol Rep* 2007;18:1347–56.

63. Huhtinen K, Suvitie P, Hiissa J, Junnila J, Huvila J, Kujari H, et al. Serum HE4 concentration differentiates malignant ovarian tumours from ovarian endometriotic cysts. *Br J Cancer* 2009;100:1315–19.

64. Hellström I, Raycraft J, Hayden-Ledbetter M, Ledbetter JA, Schummer M, McIntosh M, et al. The HE4 (WFDC2) protein is a biomarker for ovarian carcinoma. *Cancer Res* 2003; 63:3695–700.

65. Montagnana M, Lippi G, Danese E, Franchi M, Guidi GC. Usefulness of serum HE4 in endometriotic cysts. *Br J Cancer* 2009;101:548.

66. Moore RG, Brown AK, Miller MC, Skates S, Allard WJ, Verch T, et al. The use of multiple novel tumor biomarkers for the detection of ovarian carcinoma in patients with a pelvic mass. *Gynecol Oncol* 2008;108:402–8.

67. Urban N, Thorpe J, Karlan BY, McIntosh MW, Palomares MR, Daly MB, et al. Interpretation of single and serial measures of HE4 and CA125 in asymptomatic women at high risk for ovarian cancer. *Cancer Epidemiol Biomarkers Prev* 2012;21:2087–94.

68. National Collaborating Centre for Cancer. *Ovarian cancer: the recognition and initial management of ovarian cancer*. Cardiff: National Collaborating Centre for Cancer; 2011.

69. Moore RG, McMeekin DS, Brown AK, DiSilvestro P, Miller MC, Allard WJ, et al. A novel multiple marker bioassay utilizing HE4 and CA125 for the prediction of ovarian cancer in patients with a pelvic mass. *Gynecol Oncol* 2009;112:40–6.

70. Shah CA, Lowe KA, Paley P, Wallace E, Anderson GL, McIntosh MW, et al. Influence of ovarian cancer risk status on the diagnostic performance of the serum biomarkers mesothelin, HE4, and CA125. *Cancer Epidemiol Biomarkers Prev* 2009;18:1365–72.

71. Abdel-Azeez HA, Labib HA, Sharaf SM, Refaie AN. HE4 and mesothelin: novel biomarkers of ovarian carcinoma in patients with pelvic masses. *Asian Pac J Cancer Prev* 2010;11:111–16.

72. Nolen B, Velikokhatnaya L, Marrangoni A, De Geest K, Lomakin A, Bast RC Jr, et al. Serum biomarker panels for the discrimination of benign from malignant cases in patients with an adnexal mass. *Gynecol Oncol* 2010;117:440–5.

73. Granberg S, Norén H, Friberg LG. Ovarian cancer stages I and II: predictions and 5-year survival in two decades. *Gynecol Oncol* 1989;35:204–8.

74. Timmerman D, Valentin L, Bourne TH, Collins WP, Verrelst H, Vergote I; International Ovarian Tumor Analysis (IOTA) group. Terms, definitions and measurements to describe the sonographic features of adnexal tumors: a consensus opinion from the International Ovarian Tumor Analysis (IOTA) group. *Ultrasound Obstet Gynecol* 2000;16:500–5.

75. Partridge EE, Greenlee RT, Riley TL, Commins J, Ragard L, Xu JL, et al. Assessing the risk of ovarian malignancy in asymptomatic women with abnormal CA 125 and transvaginal ultrasound scans in the prostate, lung, colorectal, and ovarian screening trial. *Obstet Gynecol* 2013;121:25–31.

76. Goldstein SR, Subramanyam B, Snyder JR, Beller U, Raghavendra BN, Beckman EM. The postmenopausal cystic adnexal mass: the potential role of ultrasound in conservative management. *Obstet Gynecol* 1989;73:8–10.

77. Bourne T, Campbell S, Steer C, Whitehead MI, Collins WP. Transvaginal colour flow imaging: a possible new screening technique for ovarian cancer. *BMJ* 1989;299:1367–70.

78. Brown DL, Doubilet PM, Miller FH, Frates MC, Laing FC, DiSalvo DN, et al. Benign and malignant ovarian masses: selection of the most discriminating gray-scale and Doppler sonographic features. *Radiology* 1998;208:103–10.

79. Guerriero S, Ajossa S, Risalvato A, Lai MP, Mais V, Angiolucci M, et al. Diagnosis of adnexal malignancies by using color Doppler energy imaging as a secondary test in persistent masses. *Ultrasound Obstet Gynecol* 1998;11:277–82.

80. Schelling M, Braun M, Kuhn W, Bogner G, Gruber R, Gnirs J, et al. Combined transvaginal B-mode and color Doppler sonography for differential diagnosis of ovarian tumors: results of a multivariate logistic regression analysis. *Gynecol Oncol* 2000;77:78–86.

81. Sassone AM, Timor-Tritsch IE, Artner A, Westhoff C, Warren WB. Transvaginal sonographic characterization of ovarian disease: evaluation of a new scoring system to predict ovarian malignancy. *Obstet Gynecol* 1991;78:70–6.

82. Vuento MH, Pirhonen JP, Mäkinen JI, Laippala PJ, Grönroos M, Salmi TA. Evaluation of ovarian findings in asymptomatic postmenopausal women with color Doppler ultrasound. *Cancer* 1995;76:1214–18.

83. Stein SM, Laifer-Narin S, Johnson MB, Roman LD, Muderspach LI, Tyszka JM, et al. Differentiation of benign and malignant adnexal masses: relative value of gray-scale, color Doppler, and spectral Doppler sonography. *AJR Am J Roentgenol* 1995;164:381–6.

84. Roman LD, Muderspach LI, Stein SM, Laifer-Narin S, Groshen S, Morrow CP. Pelvic examination, tumor marker level, and gray-scale and Doppler sonography in the prediction of pelvic cancer. *Obstet Gynecol* 1997;89:493–500.

85. Kinkel K, Hricak H, Lu Y, Tsuda K, Filly RA. US characterization of ovarian masses: a meta-analysis. *Radiology* 2000;217: 803–11.

86. Guerriero S, Ajossa S, Piras S, Gerada M, Floris S, Garau N, et al. Three-dimensional quantification of tumor vascularity as a tertiary test after B-mode and power Doppler evaluation for detection of ovarian cancer. *J Ultrasound Med* 2007;26:1271–8.

87. Dai SY, Hata K, Inubashiri E, Kanenishi K, Shiota A, Ohno M, et al. Does three-dimensional power Doppler ultrasound improve the diagnostic accuracy for the prediction of adnexal malignancy? *J Obstet Gynaecol Res* 2008;34: 364–70.

88. Alcázar JL, Rodriguez D. Three-dimensional power Doppler vascular sonographic sampling for predicting ovarian cancer in cystic-solid and solid vascularized masses. *J Ultrasound Med* 2009;28:275–81.

89. Mansour GM, El-Lamie IK, El-Sayed HM, Ibrahim AM, Laban M, Abou-Louz SK, et al. Adnexal mass vascularity assessed by 3-dimensional power Doppler: does it add to the risk of malignancy index in prediction of ovarian malignancy?: four hundred-case study. *Int J Gynecol Cancer* 2009;19: 867–72.

90. Guerriero S, Alcazar JL, Ajossa S, Galvan R, Laparte C, García-Manero M, et al. Transvaginal color Doppler imaging in the detection of ovarian cancer in a large study population. *Int J Gynecol Cancer* 2010;20:781–6.

91. Alcázar JL, Guerriero S, Laparte C, Ajossa S, Jurado M. Contribution of power Doppler blood flow mapping to gray-scale ultrasound for predicting malignancy of adnexal masses in symptomatic and asymptomatic women. *Eur J Obstet Gynecol Reprod Biol* 2011;155:99–105.

92. Geomini PM, Kluivers KB, Moret E, Bremer GL, Kruitwagen RF, Mol BW. Evaluation of adnexal masses with three-dimensional ultrasonography. *Obstet Gynecol* 2006;108:1167–75.

93. Alcázar JL, Jurado M. Three-dimensional ultrasound for assessing women with gynecological cancer: a systematic review. *Gynecol Oncol* 2011;120:340–6.

94. Grab D, Flock F, Stöhr I, Nüssle K, Rieber A, Fenchel S, et al. Classification of asymptomatic adnexal masses by ultrasound, magnetic resonance imaging, and positron emission tomography. *Gynecol Oncol* 2000;77:454–9.

95. van Trappen PO, Rufford BD, Mills TD, Sohaib SA, Webb JA, Sahdev A, et al. Differential diagnosis of adnexal masses: risk of malignancy index, ultrasonography, magnetic resonance imaging, and radioimmunoscintigraphy. *Int J Gynecol Cancer* 2007;17:61–7.

96. Buist MR, Golding RP, Burger CW, Vermorken JB, Kenemans P, Schutter EM, et al. Comparative evaluation of diagnostic methods in ovarian carcinoma with emphasis on CT and MRI. *Gynecol Oncol* 1994;52:191–8.

97. Togashi K. Ovarian cancer: the clinical role of US, CT, and MRI. *Eur Radiol* 2003;13 Suppl 5:L87–104.

98. Solnik MJ, Alexander C. Ovarian incidentaloma. *Best Pract Res Clin Endocrinol Metab* 2012;26:105–16.

99. Komatsu T, Konishi I, Mandai M, Togashi K, Kawakami S, Konishi J, et al. Adnexal masses: transvaginal US and gadolinium-enhanced MR imaging assessment of intratumoral structure. *Radiology* 1996;198:109–15.

100. Sohaib SA, Mills TD, Sahdev A, Webb JA, VanTrappen PO, Jacobs IJ, et al. The role of magnetic resonance imaging and ultrasound in patients with adnexal masses. *Clin Radiol* 2005;60:340–8.

101. Yamashita Y, Torashima M, Hatanaka Y, Harada M, Higashida Y, Takahashi M, et al. Adnexal masses: accuracy of characterization with transvaginal US and precontrast and postcontrast MR imaging. *Radiology* 1995;194:557–65.

102. Hricak H, Chen M, Coakley FV, Kinkel K, Yu KK, Sica G, et al. Complex adnexal masses: detection and characterization with MR imaging—multivariate analysis. *Radiology* 2000; 214:39–46.

103. Katayama M, Masui T, Kobayashi S, Ito T, Sakahara H, Nozaki A, et al. Diffusion-weighted echo planar imaging of ovarian tumors: is it useful to measure apparent diffusion coefficients? *J Comput Assist Tomogr* 2002;26:250–6.

104. Adusumilli S, Hussain HK, Caoili EM, Weadock WJ, Murray JP, Johnson TD, et al. MRI of sonographically indeterminate adnexal masses. *AJR Am J Roentgenol* 2006;187:732–40.

105. Fujii S, Kakite S, Nishihara K, Kanasaki Y, Harada T, Kigawa J, et al. Diagnostic accuracy of diffusion-weighted imaging

in differentiating benign from malignant ovarian lesions. *J Magn Reson Imaging* 2008;28:1149–56.

106. Thomassin-Naggara I, Daraï E, Cuenod CA, Fournier L, Toussaint I, Marsault C, et al. Contribution of diffusion-weighted MR imaging for predicting benignity of complex adnexal masses. *Eur Radiol* 2009;19:1544–52.

107. Thomassin-Naggara I, Toussaint I, Perrot N, Rouzier R, Cuenod CA, Bazot M, et al. Characterization of complex adnexal masses: value of adding perfusion- and diffusion-weighted MR imaging to conventional MR imaging. *Radiology* 2011;258:793–803.

108. Bernardin L, Dilks P, Liyanage S, Miquel ME, Sahdev A, Rockall A. Effectiveness of semi-quantitative multiphase dynamic contrast-enhanced MRI as a predictor of malignancy in complex adnexal masses: radiological and pathological correlation. *Eur Radiol* 2012;22:880–90.

109. Mohaghegh P, Rockall AG. Imaging strategy for early ovarian cancer: characterization of adnexal masses with conventional and advanced imaging techniques. *Radiographics* 2012;32: 1751–73.

110. Dhanda S, Thakur M, Kerkar R, Jagmohan P. Diffusion-weighted imaging of gynecologic tumors: diagnostic pearls and potential pitfalls. *Radiographics* 2014;34:1393–416.

111. Kinkel K, Lu Y, Mehdizade A, Pelte MF, Hricak H. Indeterminate ovarian mass at US: incremental value of second imaging test for characterization—meta-analysis and Bayesian analysis. *Radiology* 2005;236:85–94.

112. Spencer JA, Ghattamaneni S. MR imaging of the sono-graphically indeterminate adnexal mass. *Radiology* 2010; 256:677–94.

113. Anthoulakis C, Nikoloudis N. Pelvic MRI as the "gold standard" in the subsequent evaluation of ultrasound-indeterminate adnexal lesions: a systematic review. *Gynecol Oncol* 2014; 132:661–8.

114. Fenchel S, Grab D, Nuessle K, Kotzerke J, Rieber A, Kreienberg R, et al. Asymptomatic adnexal masses: correlation of FDG PET and histopathologic findings. *Radiology* 2002; 223:780–8.

115. Wahl RL, Javadi MS, Eslamy H, Shruti A, Bristow R. The roles of fluorodeoxyglucose-PET/computed tomography in ovarian cancer: diagnosis, assessing response, and detecting recurrence. *PET Clin* 2010;5:447–61.

116. Zor E, Stokkel MP, Ozalp S, Vardareli E, Yalçin OT, Ak I. F18-FDG coincidence-PET in patients with suspected gynecological malignancy. *Acta Radiol* 2006;47:612–17.

117. Tingulstad S, Hagen B, Skjeldestad FE, Onsrud M, Kiserud T, Halvorsen T, et al. Evaluation of a risk of malignancy index based on serum CA125, ultrasound findings and menopausal status in the pre-operative diagnosis of pelvic masses. *Br J Obstet Gynaecol* 1996;103:826–31.

118. Tingulstad S, Hagen B, Skjeldestad FE, Halvorsen T, Nustad K, Onsrud M. The risk-of-malignancy index to evaluate potential ovarian cancers in local hospitals. *Obstet Gynecol* 1999; 93:448–52.

119. Torres JC, Derchain SF, Faúndes A, Gontijo RC, Martinez EZ, Andrade LA. Risk-of-malignancy index in preoperative evaluation of clinically restricted ovarian cancer. *Sao Paulo Med J* 2002;120:72–6.

120. Geomini P, Kruitwagen R, Bremer GL, Cnossen J, Mol BW. The accuracy of risk scores in predicting ovarian malignancy: a systematic review. *Obstet Gynecol* 2009;113:384–94.

121. Håkansson F, Høgdall EV, Nedergaard L, Lundvall L, Engelholm SA, Pedersen AT, et al.; Danish 'pelvic mass' ovarian cancer study. Risk of malignancy index used as a diagnostic tool in a tertiary centre for patients with a pelvic mass. *Acta Obstet Gynecol Scand* 2012;91:496–502.

122. Davies AP, Jacobs I, Woolas R, Fish A, Oram D. The adnexal mass: benign or malignant? Evaluation of a risk of malignancy index. *Br J Obstet Gynaecol* 1993;100:927–31.

123. Timmerman D, Testa AC, Bourne T, Ferrazzi E, Ameye L, Konstantinovic ML, et al.; International Ovarian Tumor Analysis Group. Logistic regression model to distinguish between the benign and malignant adnexal mass before surgery: a multicenter study by the International Ovarian Tumor Analysis Group. *J Clin Oncol* 2005;23:8794–801.

124. Timmerman D, Ameye L, Fischerova D, Epstein E, Melis GB, Guerriero S, et al. Simple ultrasound rules to distinguish between benign and malignant adnexal masses before surgery: prospective validation by IOTA group. *BMJ* 2010; 341:c6839.

125. Van Holsbeke C, Van Calster B, Bourne T, Ajossa S, Testa AC, Guerriero S, et al. External validation of diagnostic models to estimate the risk of malignancy in adnexal masses. *Clin Cancer Res* 2012;18:815–25.

126. Van Calster B, Timmerman D, Valentin L, McIndoe A, Ghaem-Maghami S, Testa AC, et al. Triaging women with ovarian masses for surgery: observational diagnostic study to compare RCOG guidelines with an International Ovarian Tumour Analysis (IOTA) group protocol. *BJOG* 2012;119:662–71.

127. Sayasneh A, Wynants L, Preisler J, Kaijser J, Johnson S, Stalder C, et al. Multicentre external validation of IOTA prediction models and RMI by operators with varied training. *Br J Cancer* 2013;108:2448–54.

128. Sayasneh A, Kaijser J, Preisler J, Johnson S, Stalder C, Husicka R, et al. A multicenter prospective external validation of the diagnostic performance of IOTA simple descriptors and rules to characterize ovarian masses. *Gynecol Oncol* 2013;130:140–6.

129. Kaijser J, Sayasneh A, Van Hoorde K, Ghaem-Maghami S, Bourne T, Timmerman D, et al. Presurgical diagnosis of adnexal tumours using mathematical models and scoring systems: a systematic review and meta-analysis. *Hum Reprod Update* 2014;20:449–62.

130. Moore RG, Jabre-Raughley M, Brown AK, Robison KM, Miller MC, Allard WJ, et al. Comparison of a novel multiple marker assay vs the Risk of Malignancy Index for the prediction of epithelial ovarian cancer in patients with a pelvic mass. *Am J Obstet Gynecol* 2010;203:228.e1–6.

131. Li F, Tie R, Chang K, Wang F, Deng S, Lu W, et al. Does risk for ovarian malignancy algorithm excel human epididymis protein 4 and ca125 in predicting epithelial ovarian cancer: a meta-analysis. *BMC Cancer* 2012;12:258.

132. Sandri MT, Bottari F, Franchi D, Boveri S, Candiani M, Ronzoni S, et al. Comparison of HE4, CA125 and ROMA algorithm in women with a pelvic mass: correlation with pathological outcome. *Gynecol Oncol* 2013;128:233–8.

133. Kaijser J, Van Gorp T, Van Hoorde K, Van Holsbeke C, Sayasneh A, Vergote I, et al. A comparison between an ultrasound based prediction model (LR2) and the Risk of Ovarian Malignancy Algorithm (ROMA) to assess the risk of malignancy in women with an adnexal mass. *Gynecol Oncol* 2013;129:377–83.

134. Fung ET. A recipe for proteomics diagnostic test development: the OVA1 test, from biomarker discovery to FDA clearance. *Clin Chem* 2010;56:327–9.

135. Ueland FR, Desimone CP, Seamon LG, Miller RA, Goodrich S, Podzielinski I, et al. Effectiveness of a multivariate index assay in the preoperative assessment of ovarian tumors. *Obstet Gynecol* 2011;117:1289–97.

136. Bristow RE, Smith A, Zhang Z, Chan DW, Crutcher G, Fung ET, et al. Ovarian malignancy risk stratification of the adnexal mass using a multivariate index assay. *Gynecol Oncol* 2013;128:252–9.

137. Longoria TC, Ueland FR, Zhang Z, Chan DW, Smith A, Fung ET, et al. Clinical performance of a multivariate index assay for detecting early-stage ovarian cancer. *Am J Obstet Gynecol* 2014;210:78.e1–9.

138. Hall DA, McCarthy KA. The significance of the postmenopausal simple adnexal cyst. *J Ultrasound Med* 1986;5:503–5.

139. Andolf E, Jörgensen C. Cystic lesions in elderly women, diagnosed by ultrasound. *Br J Obstet Gynaecol* 1989;96:1076–9.

140. Granberg S, Norström A, Wikland M. Tumors in the lower pelvis as imaged by vaginal sonography. *Gynecol Oncol* 1990;37:224–9.

141. Luxman D, Bergman A, Sagi J, David MP. The postmenopausal adnexal mass: correlation between ultrasonic and pathologic findings. *Obstet Gynecol* 1991;77:726–8.

142. Valentin L, Sladkevicius P, Marsàl K. Limited contribution of Doppler velocimetry to the differential diagnosis of extrauterine pelvic tumors. *Obstet Gynecol* 1994;83:425–33.

143. Shalev E, Eliyahu S, Peleg D, Tsabari A. Laparoscopic management of adnexal cystic masses in postmenopausal women. *Obstet Gynecol* 1994;83:594–6.

144. Kroon E, Andolf E. Diagnosis and follow-up of simple ovarian cysts detected by ultrasound in postmenopausal women. *Obstet Gynecol* 1995;85:211–14.

145. Strigini FA, Gadducci A, Del Bravo B, Ferdeghini M, Genazzani AR. Differential diagnosis of adnexal masses with transvaginal sonography, color flow imaging, and serum CA 125 assay in pre- and postmenopausal women. *Gynecol Oncol* 1996;61:68–72.

146. Aubert JM, Rombaut C, Argacha P, Romero F, Leira J, Gomez-Bolea F. Simple adnexal cysts in postmenopausal women: conservative management. *Maturitas* 1998;30:51–4.

147. Bailey CL, Ueland FR, Land GL, DePriest PD, Gallion HH, Kryscio RJ, et al. The malignant potential of small cystic ovarian tumors in women over 50 years of age. *Gynecol Oncol* 1998;69:3–7.

148. Reimer T, Gerber B, Müller H, Jeschke U, Krause A, Friese K. Differential diagnosis of peri- and postmenopausal ovarian cysts. *Maturitas* 1999;31:123–32.

149. Ekerhovd E, Wienerroith H, Staudach A, Granberg S. Preoperative assessment of unilocular adnexal cysts by transvaginal ultrasonography: a comparison between ultrasonographic morphologic imaging and histopathologic diagnosis. *Am J Obstet Gynecol* 2001;184:48–54.

150. Sarkar M, Wolf MG. Simple ovarian cysts in postmenopausal women: scope of conservative management. *Eur J Obstet Gynecol Reprod Biol* 2012;162:75–8.

151. Annaiah TK, Reynolds SF, Lopez C. Histology and prevalence of ovarian tumours in postmenopausal women: is follow-up required in all cases? *J Obstet Gynaecol* 2012;32:267–70.

152. Moran O, Menczer J, Ben-Baruch G, Lipitz S, Goor E. Cytologic examination of ovarian cyst fluid for the distinction between benign and malignant tumors. *Obstet Gynecol* 1993;82:444–6.

153. Gaetje R, Popp LW. Is differentiation of benign and malignant cystic adnexal masses possible by evaluation of cysts fluids with respect to color, cytology, steroid hormones, and tumor markers? *Acta Obstet Gynecol Scand* 1994;73:502–7.

154. Vercellini P, Oldani S, Felicetta I, Bramante T, Rognoni MT, Crosignani PG. The value of cyst puncture in the differential diagnosis of benign ovarian tumours. *Hum Reprod* 1995;10:1465–9.

155. Ganjei P, Dickinson B, Harrison TA, Nassiri M, Lu Y. Aspiration cytology of neoplastic and non-neoplastic ovarian cysts: is it accurate? *Int J Gynecol Pathol* 1996;15:94–101.

156. Higgins RV, Matkins JF, Marroum MC. Comparison of fine-needle aspiration cytologic findings of ovarian cysts with ovarian histologic findings. *Am J Obstet Gynecol* 1999;180:550–3.

157. Martínez-Onsurbe P, Ruiz Villaespesa A, Sanz Anquela JM, Valenzuela Ruiz PL. Aspiration cytology of 147 adnexal cysts with histologic correlation. *Acta Cytol* 2001;45:941–7.

158. Bonilla-Musoles F, Ballester MJ, Simon C, Serra V, Raga F. Is avoidance of surgery possible in patients with perimenopausal ovarian tumors using transvaginal ultrasound and duplex color Doppler sonography? *J Ultrasound Med* 1993;12:33–9.

159. Perrin RG, Bernstein M. Iatrogenic seeding of anaplastic astrocytoma following stereotactic biopsy. *J Neurooncol* 1998;36:243–6.

160. Kim JE, Kim CY, Kim DG, Jung HW. Implantation metastasis along the stereotactic biopsy tract in anaplastic astrocytoma: a case report. *J Neurooncol* 2003;61:215–18.

161. Sainz de la Cuesta R, Goff BA, Fuller AF Jr, Nikrui N, Eichhorn JH, Rice LW. Prognostic importance of intra-operative rupture of malignant ovarian epithelial neoplasms. *Obstet Gynecol* 1994;84:1–7.

162. Vergote I, De Brabanter J, Fyles A, Bertelsen K, Einhorn N, Sevelda P, et al. Prognostic importance of degree of differentiation and cyst rupture in stage I invasive epithelial ovarian carcinoma. *Lancet* 2001;357:176–82.

163. Mizuno M, Kikkawa F, Shibata K, Kajiyama H, Suzuki T, Ino K, et al. Long-term prognosis of stage I ovarian carcinoma. Prognostic importance of intraoperative rupture. *Oncology* 2003;65:29–36.

164. Vergote I, De Wever I, Tjalma W, Van Gramberen M, Decloedt J, van Dam P. Neoadjuvant chemotherapy or primary debulking surgery in advanced ovarian carcinoma: a retrospective analysis of 285 patients. *Gynecol Oncol* 1998;71:431–6.

165. Chan YM, Ng TY, Ngan HY, Wong LC. Quality of life in women treated with neoadjuvant chemotherapy for advanced ovarian cancer: a prospective longitudinal study. *Gynecol Oncol* 2003;88:9–16.

167. Chou LY, Sheu BC, Chang DY, Huang SC, Chen SY, Hsu WC, et al. Comparison between transumbilical and transabdominal ports for the laparoscopic retrieval of benign adnexal masses: a randomized trial. *Eur J Obstet Gynecol Reprod Biol* 2010;153:198–202.

166. Ghezzi F, Cromi A, Uccella S, Siesto G, Bergamini V, Bolis P. Transumbilical surgical specimen retrieval: a viable refinement of laparoscopic surgery for pelvic masses. *BJOG* 2008;115:1316–20.

168. Zanatta A, Rosin MM, Gibran L. Laparoscopy as the most effective tool for management of postmenopausal complex adnexal masses when expectancy is not advisable. *J Minim Invasive Gynecol* 2012;19:554–61.

169. Ghezzi F, Cromi A, Uccella S, Bogani G, Serati M, Bolis P. Transumbilical versus transvaginal retrieval of surgical specimens at laparoscopy: a randomized trial. *Am J Obstet Gynecol* 2012;207:112.e1–6.

170. Uccella S, Cromi A, Bogani G, Casarin J, Serati M, Ghezzi F. Transvaginal specimen extraction at laparoscopy without concomitant hysterectomy: our experience and systematic review of the literature. *J Minim Invasive Gynecol* 2013;20:583–90.

171. Stratton JF, Tidy JA, Paterson ME. The surgical management of ovarian cancer. *Cancer Treat Rev* 2001;27:111–18.

172. Whitehouse M. A policy framework for commissioning cancer services. *BMJ* 1995;310:1425–6.

173. Luesley D. Improving outcomes in gynaecological cancers. *BJOG* 2000;107:1061–3.

174. Geomini PM, Kruitwagen RF, Bremer GL, Massuger L, Mol BW. Should we centralise care for the patient suspected of having ovarian malignancy? *Gynecol Oncol* 2011;122:95–9.

175. Junor EJ, Hole DJ, McNulty L, Mason M, Young J. Specialist gynaecologists and survival outcome in ovarian cancer: a Scottish national study of 1866 patients. *Br J Obstet Gynaecol* 1999;106:1130–6.

Appendix I: Explanation of guidelines and evidence levels

Clinical guidelines are: 'systematically developed statements which assist clinicians and patients in making decisions about appropriate treatment for specific conditions'. Each guideline is systematically developed using a standardised methodology. Exact details of this process can be found in Clinical Governance Advice No. 1 *Development of RCOG Green-top Guidelines* (available on the RCOG website at http://www.rcog.org.uk/green-top-development). These recommendations are not intended to dictate an exclusive course of management or treatment. They must be evaluated with reference to individual patient needs, resources and limitations unique to the institution and variations in local populations. It is hoped that this process of local ownership will help to incorporate these guidelines into routine practice. Attention is drawn to areas of clinical uncertainty where further research may be indicated.

The evidence used in this guideline was graded using the scheme below and the recommendations formulated in a similar fashion with a standardised grading scheme.

Classification of evidence levels

1++ High-quality meta-analyses, systematic reviews of randomised controlled trials or randomised controlled trials with a very low risk of bias

1+ Well-conducted meta-analyses, systematic reviews of randomised controlled trials or randomised controlled trials with a low risk of bias

1– Meta-analyses, systematic reviews of randomised controlled trials or randomised controlled trials with a high risk of bias

2++ High-quality systematic reviews of case–control or cohort studies or high-quality case–control or cohort studies with a very low risk of confounding, bias or chance and a high probability that the relationship is causal

2+ Well-conducted case–control or cohort studies with a low risk of confounding, bias or chance and a moderate probability that the relationship is causal

2– Case–control or cohort studies with a high risk of confounding, bias or chance and a significant risk that the relationship is not causal

3 Non-analytical studies, e.g. case reports, case series

4 Expert opinion

Grades of recommendations

A At least one meta-analysis, systematic review or randomised controlled trial rated as 1++ and directly applicable to the target population; or A systematic review of randomised controlled trials or a body of evidence consisting principally of studies rated as 1+ directly applicable to the target population and demonstrating overall consistency of results

B A body of evidence including studies rated as 2++ directly applicable to the target population, and demonstrating overall consistency of results; or Extrapolated evidence from studies rated as 1++ or 1+

C A body of evidence including studies rated as 2+ directly applicable to the target population and demonstrating overall consistency of results; or Extrapolated evidence from studies rated as 2++

D Evidence level 3 or 4; or Extrapolated evidence from studies rated as 2+

Good practice point

✓ Recommended best practice based on the clinical experience of the guideline development group

Appendix II: Clinical algorithm for the management of postmenopausal women with ovarian cysts

Abbreviations

BSO bilateral salingo-oophorectomy
CT computed tomography
MDT multidisciplinary team
RMI risk of malignancy index
TAH total abdominal hysterectomy
TAS transabdominal scanning
TVS transvaginal scanning

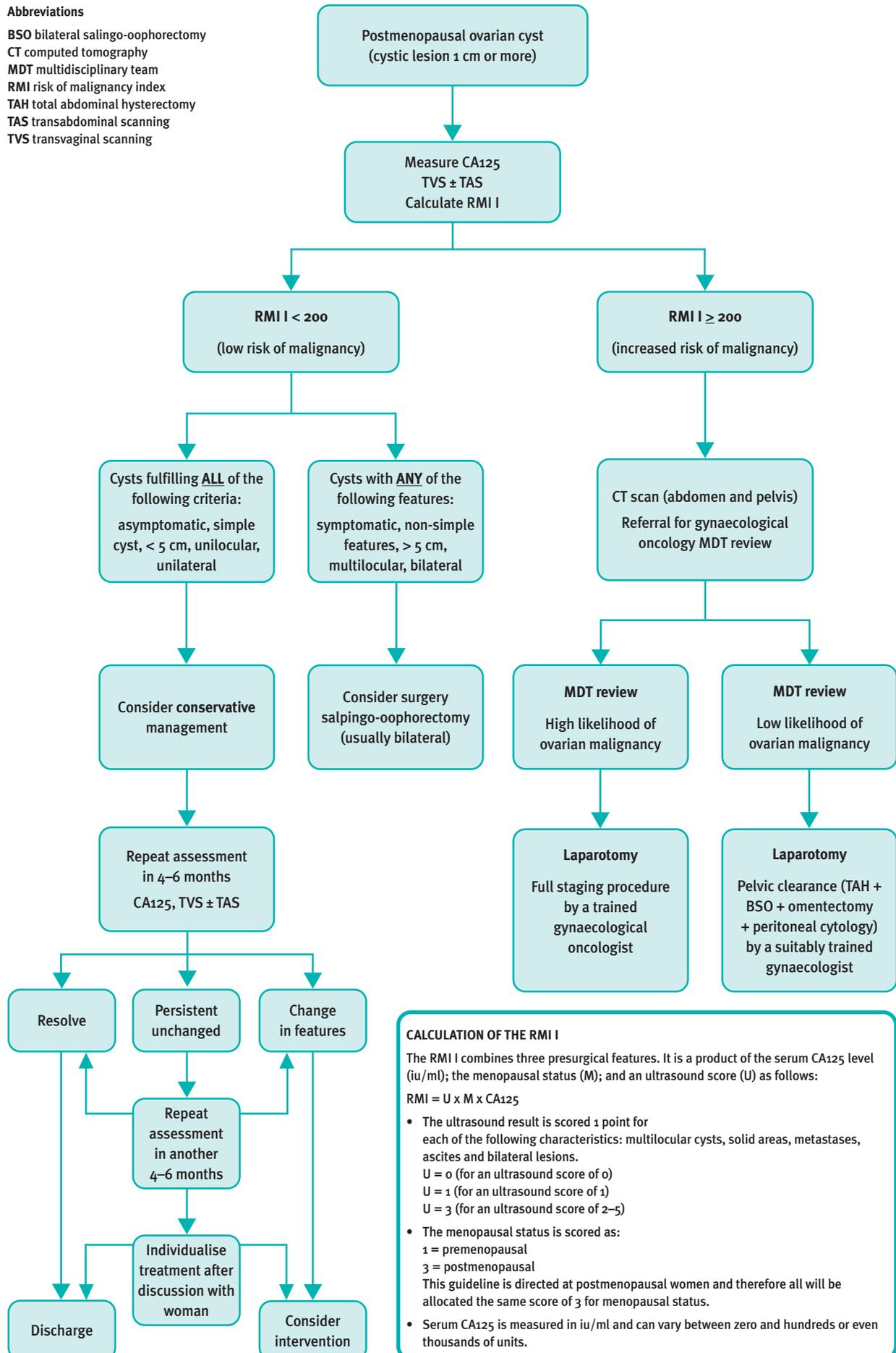

Postmenopausal ovarian cyst
(cystic lesion 1 cm or more)

↓

Measure CA125
TVS ± TAS
Calculate RMI I

```
        ┌──────────────────────────┴──────────────────────────┐
```

RMI I < 200
(low risk of malignancy)

RMI I ≥ 200
(increased risk of malignancy)

Cysts fulfilling **ALL** of the following criteria:
asymptomatic, simple cyst, < 5 cm, unilocular, unilateral

Cysts with **ANY** of the following features:
symptomatic, non-simple features, > 5 cm, multilocular, bilateral

CT scan (abdomen and pelvis)
Referral for gynaecological oncology MDT review

Consider **conservative** management

Consider surgery salpingo-oophorectomy (usually bilateral)

MDT review
High likelihood of ovarian malignancy

MDT review
Low likelihood of ovarian malignancy

Repeat assessment in 4–6 months
CA125, TVS ± TAS

Laparotomy
Full staging procedure by a trained gynaecological oncologist

Laparotomy
Pelvic clearance (TAH + BSO + omentectomy + peritoneal cytology) by a suitably trained gynaecologist

Resolve

Persistent unchanged

Change in features

Repeat assessment in another 4–6 months

Individualise treatment after discussion with woman

Discharge

Consider intervention

CALCULATION OF THE RMI I

The RMI I combines three presurgical features. It is a product of the serum CA125 level (iu/ml); the menopausal status (M); and an ultrasound score (U) as follows:

RMI = U x M x CA125

- The ultrasound result is scored 1 point for each of the following characteristics: multilocular cysts, solid areas, metastases, ascites and bilateral lesions.
  U = 0 (for an ultrasound score of 0)
  U = 1 (for an ultrasound score of 1)
  U = 3 (for an ultrasound score of 2–5)

- The menopausal status is scored as:
  1 = premenopausal
  3 = postmenopausal
  This guideline is directed at postmenopausal women and therefore all will be allocated the same score of 3 for menopausal status.

- Serum CA125 is measured in iu/ml and can vary between zero and hundreds or even thousands of units.

The review process will commence in 2019, unless otherwise indicated.